Artrosi della spalla

www.fisiokinesiterapia.biz

Artrosi scapolo-omerale centrata



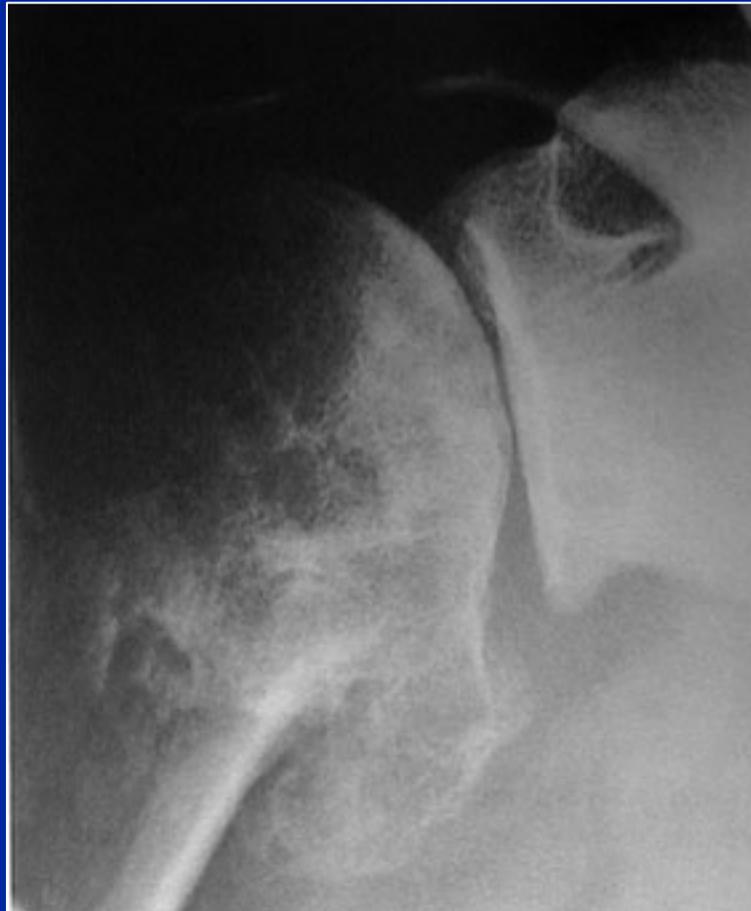

Artrosi scapolo-omerale centrata



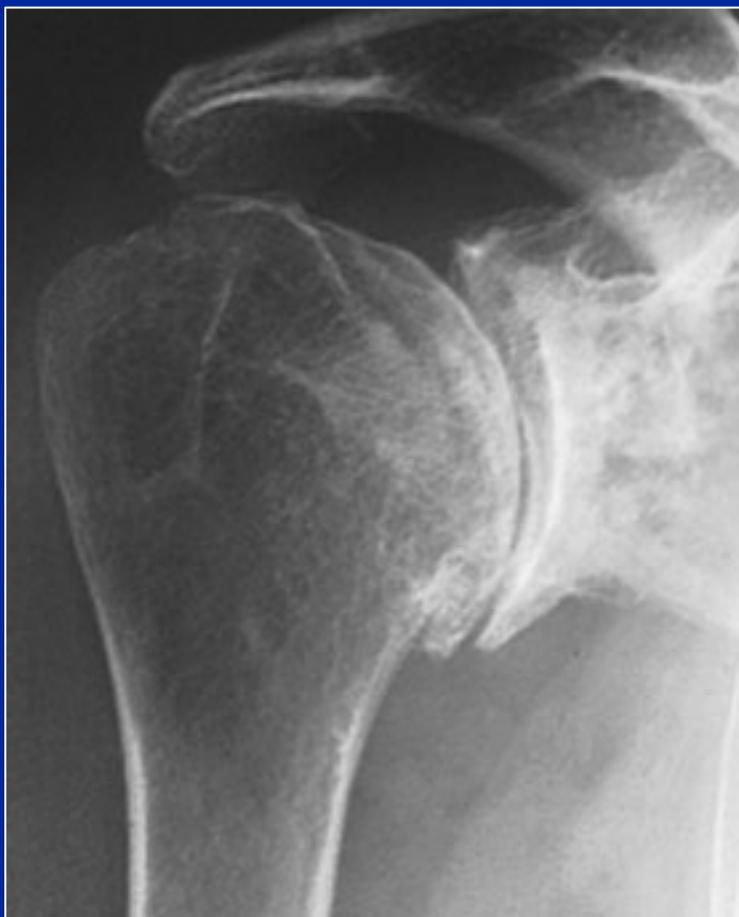

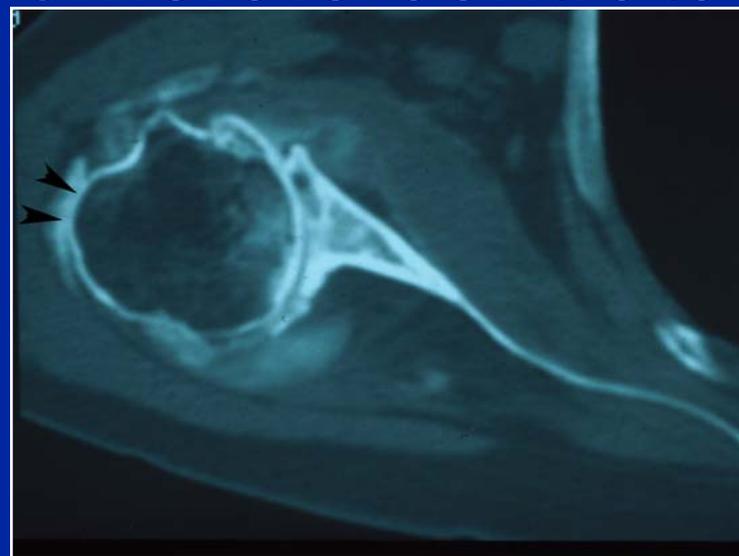

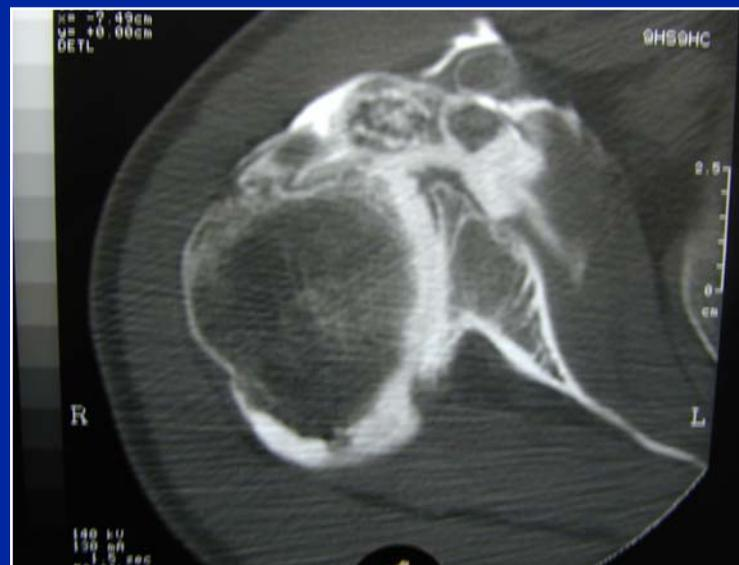

Artrosi scapolo-omerale



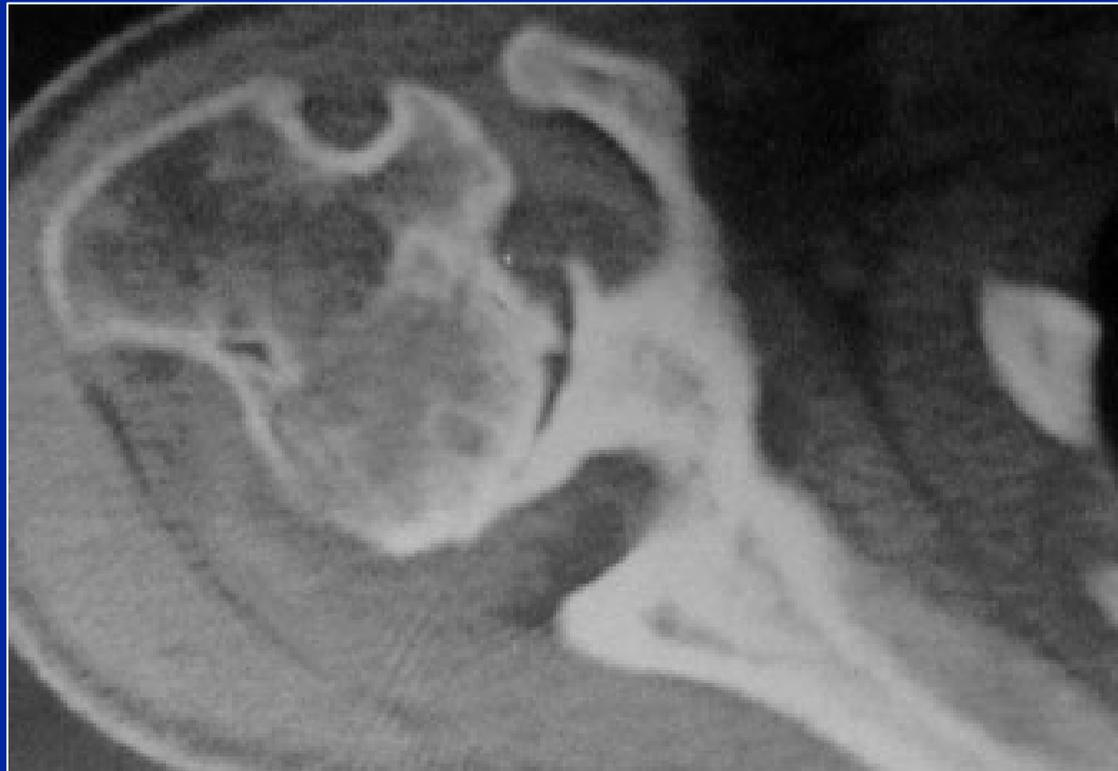

L'artrosi scapolo-omerale si sviluppa spesso in seguito a rottura della cuffia



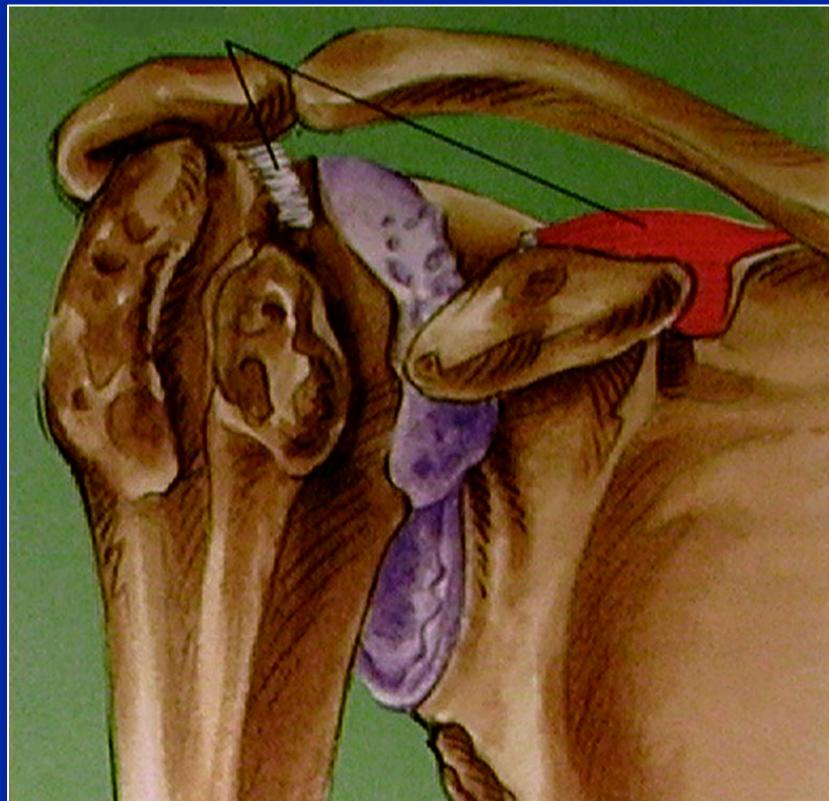

Artrosi scapolo-omerale con ascensione della testa



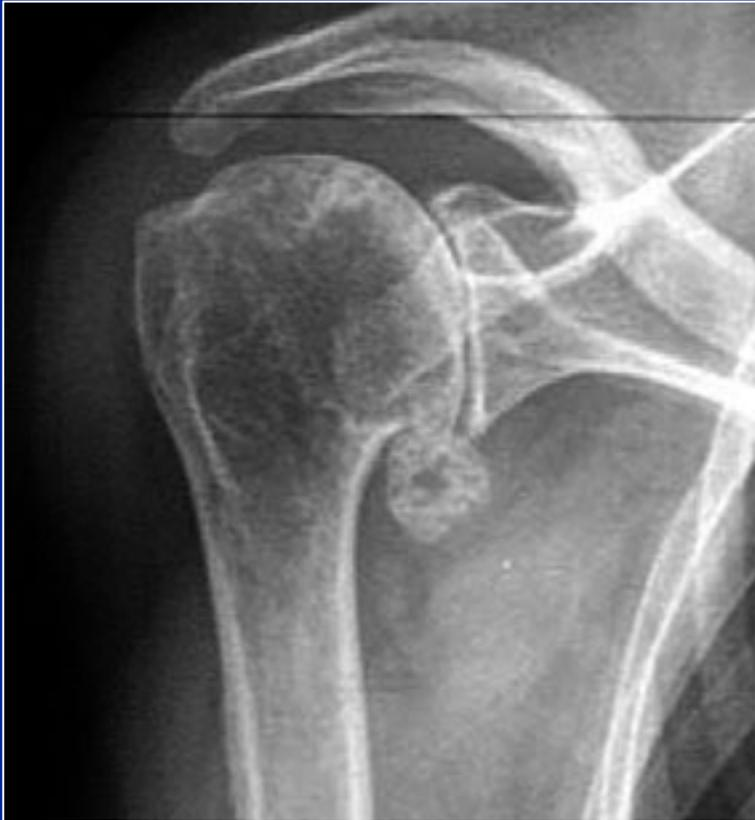

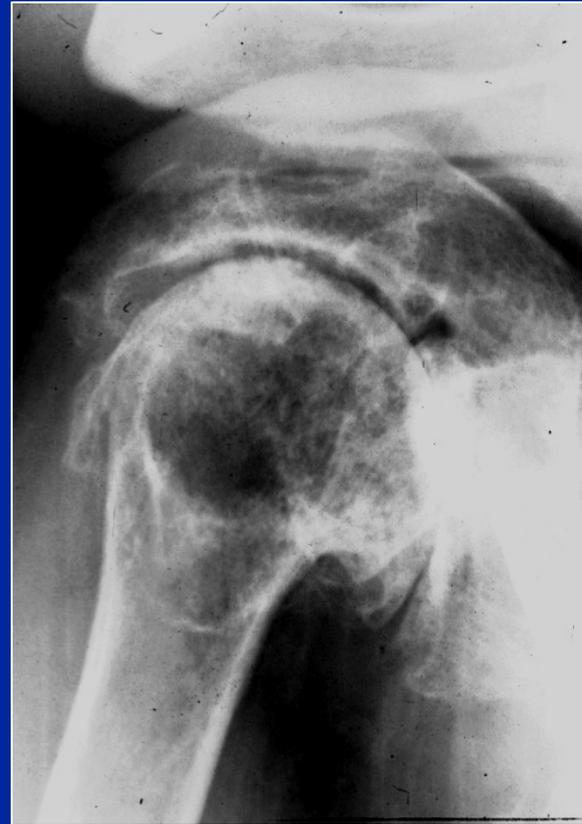

Protesi cefalica di Neer



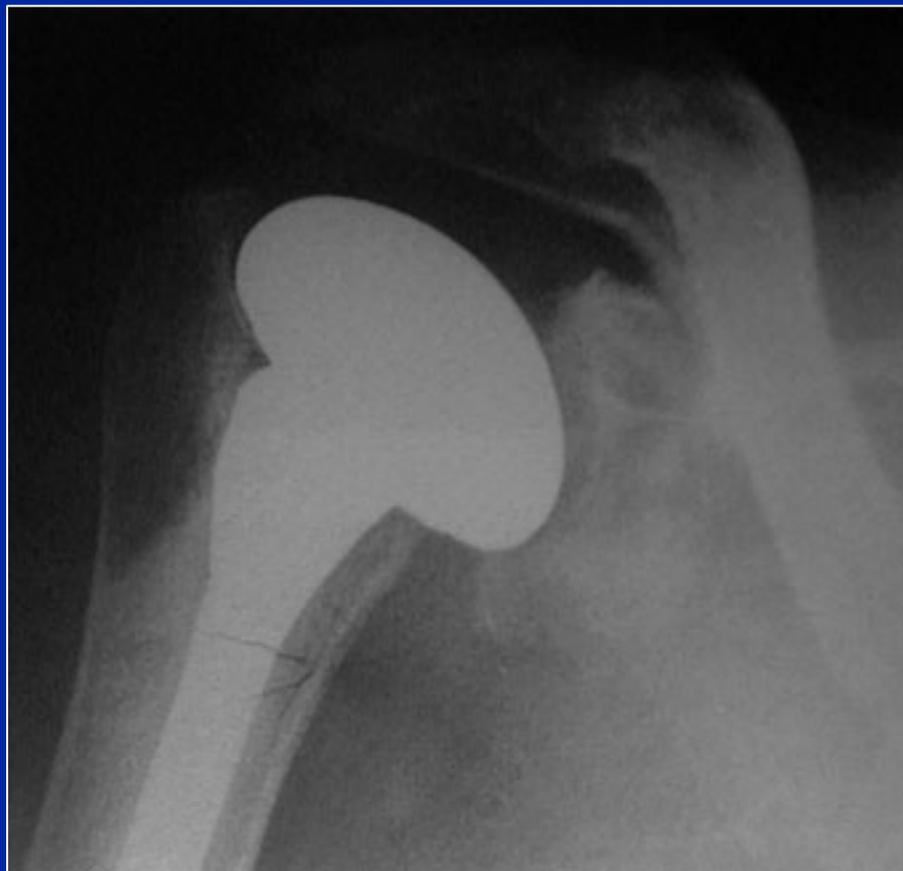

Protesi totale della spalla



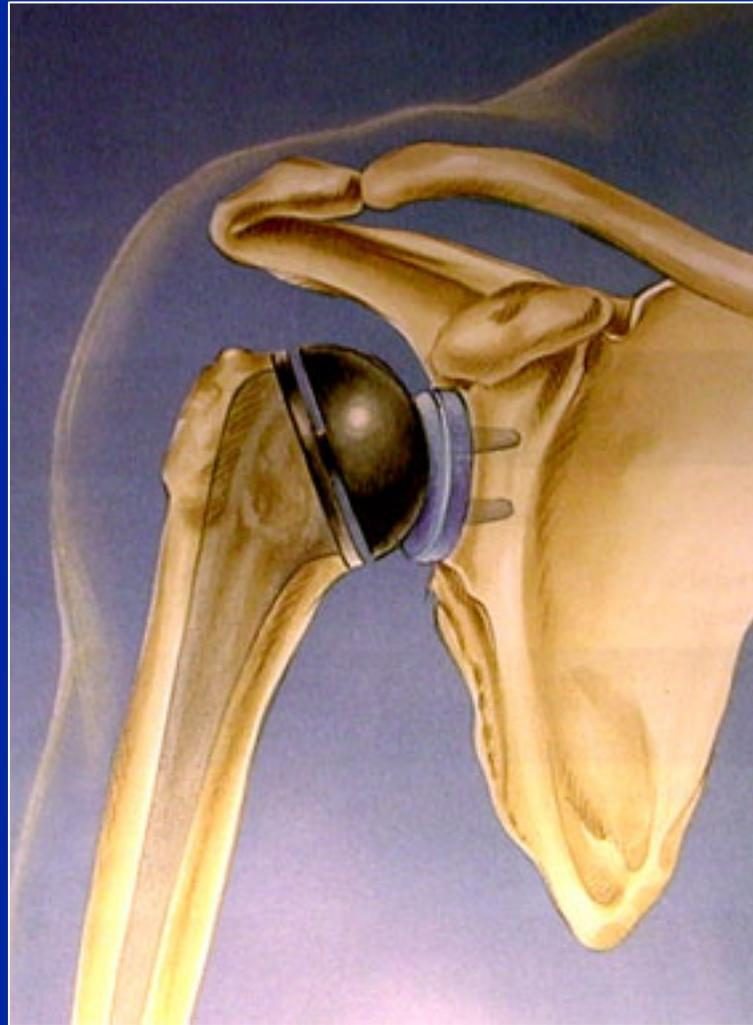

Neer

Protesi di spalla

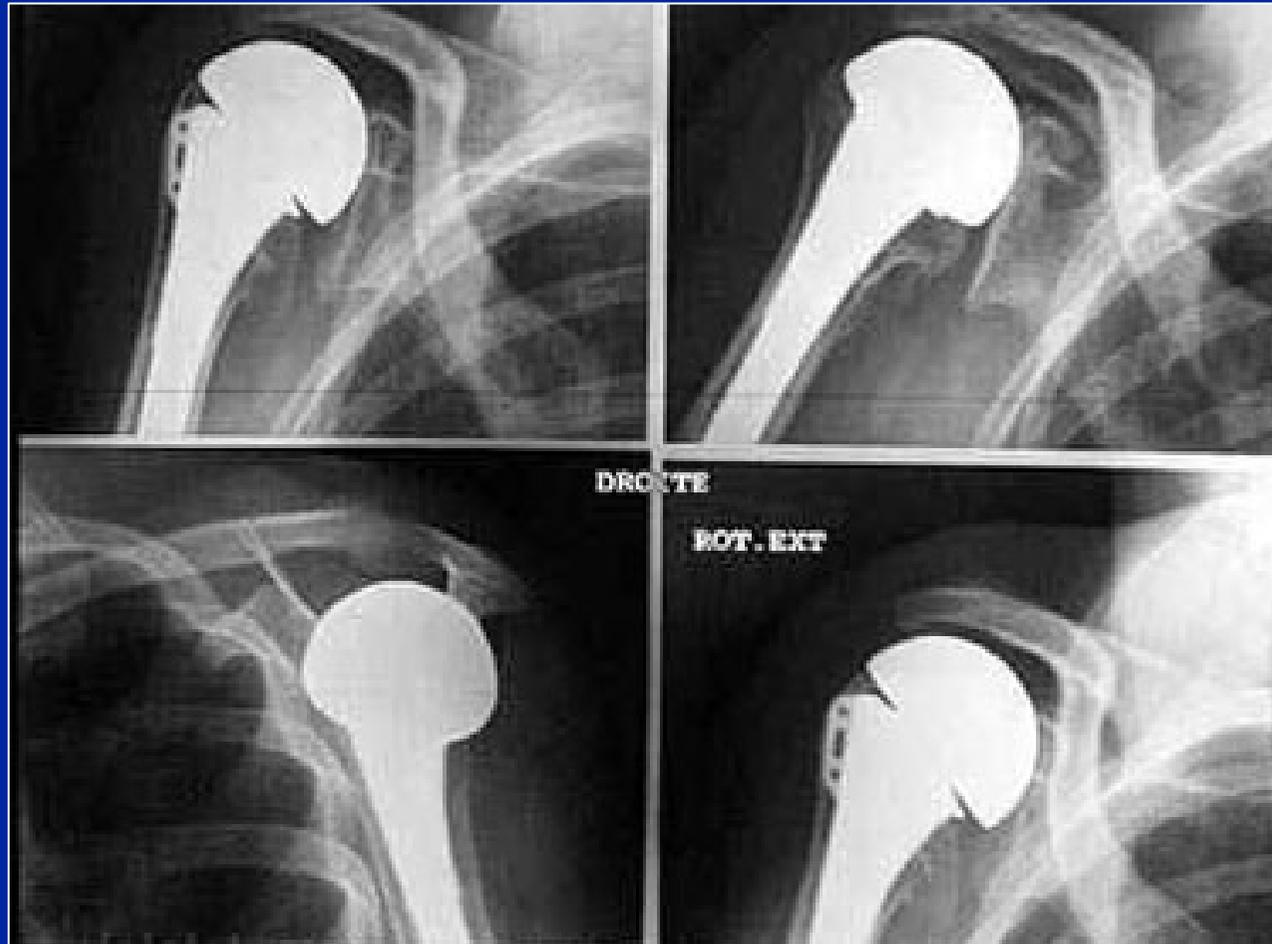

Evoluzione sfavorevole con l'ascensione della protesi verso l'acromion

Protesi di spalla

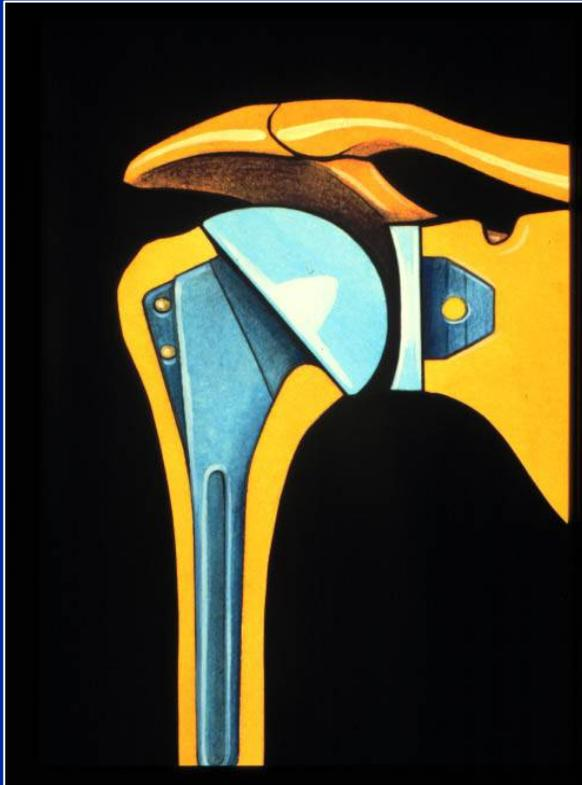

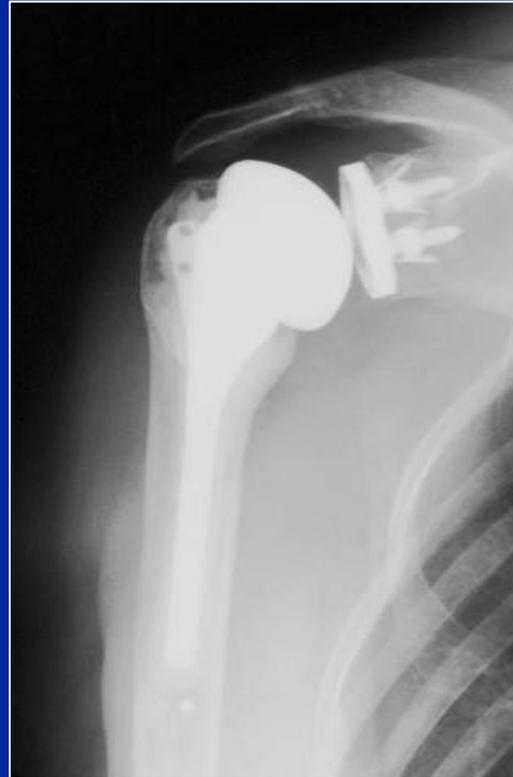

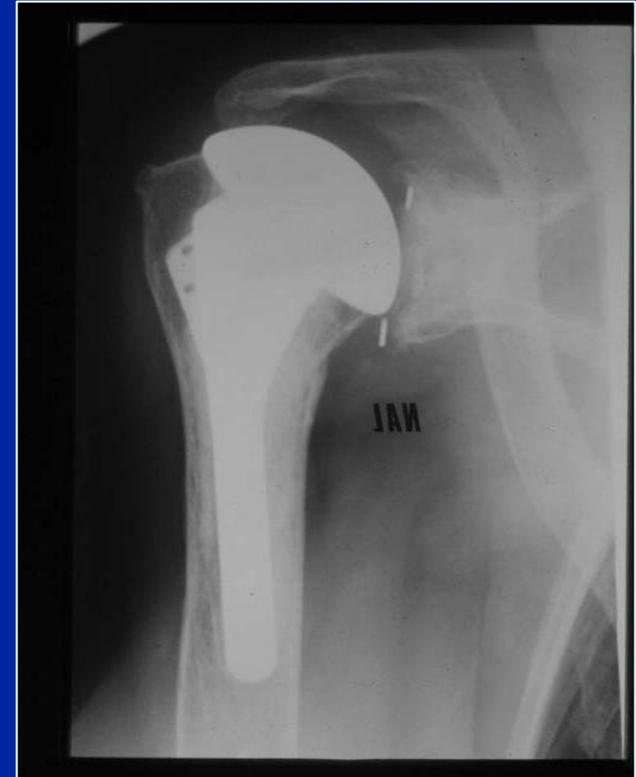

Protesi « Aequalis »

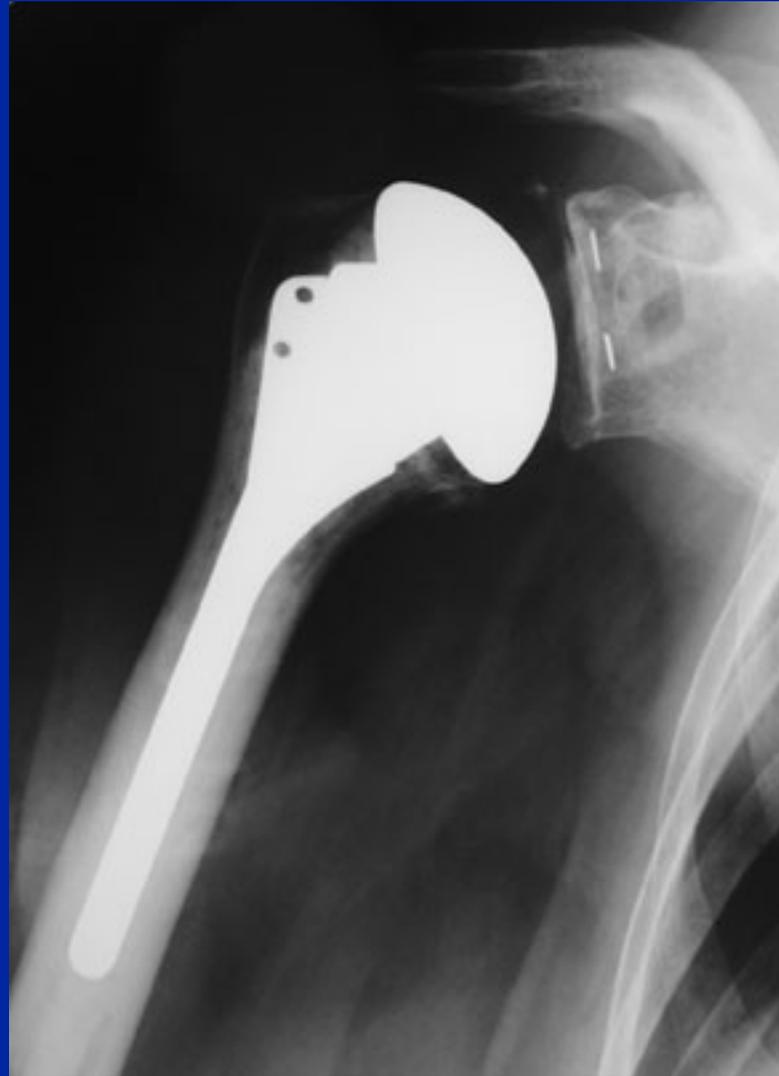

www.fisiokinesiterapia.biz

Protesi inversa di Grammont

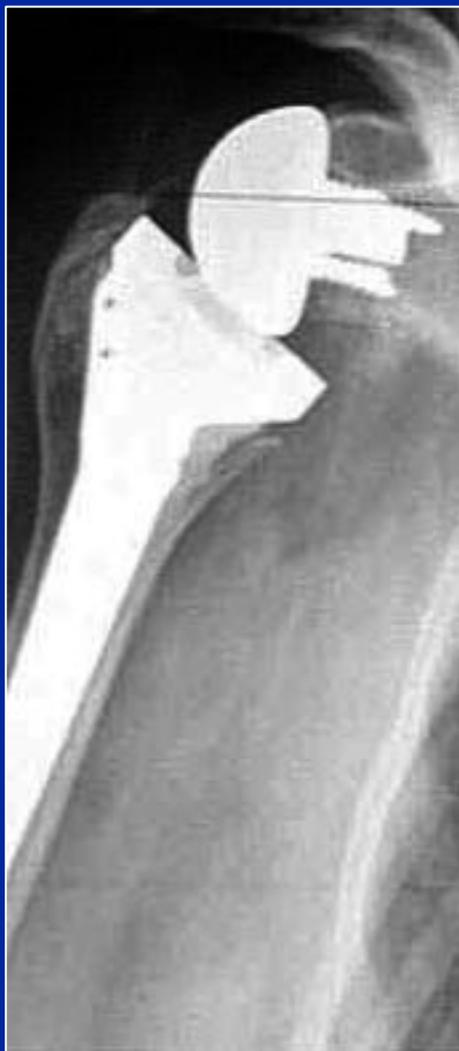

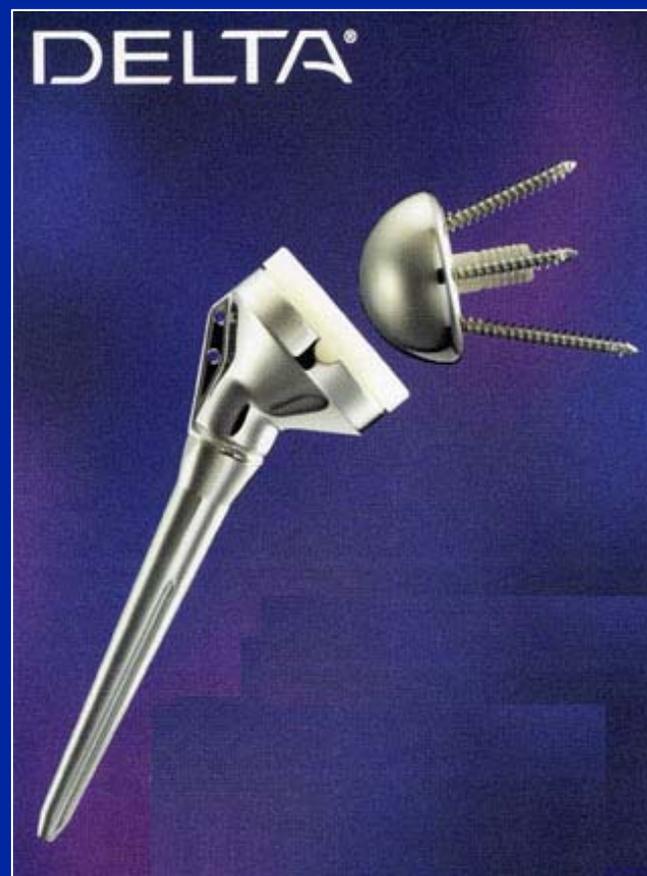

Protesi inversa di Grammont





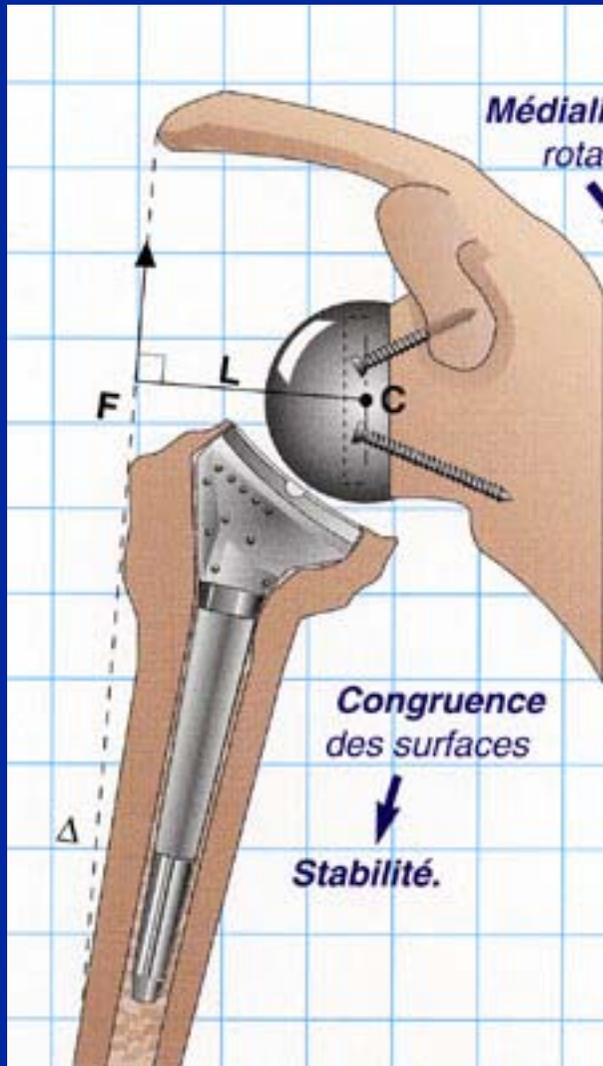

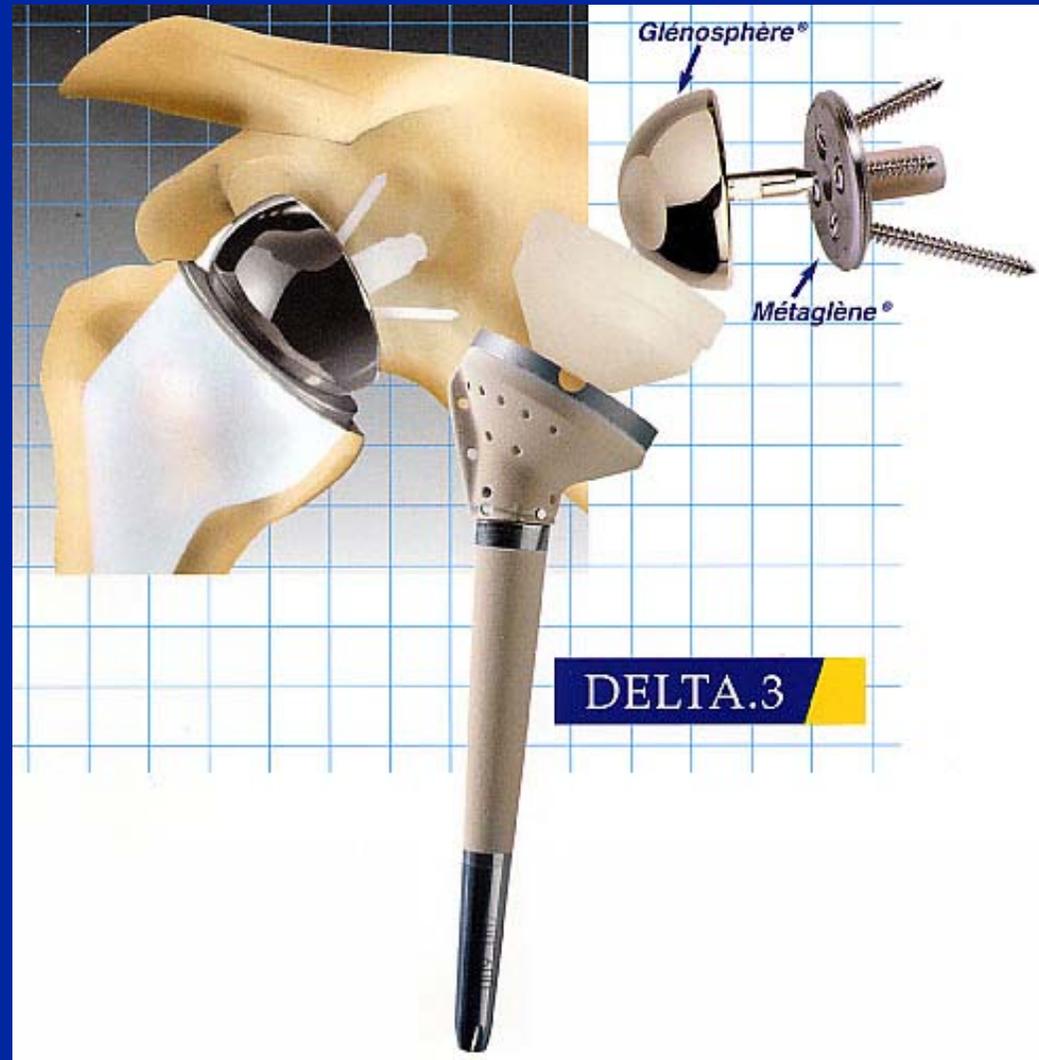

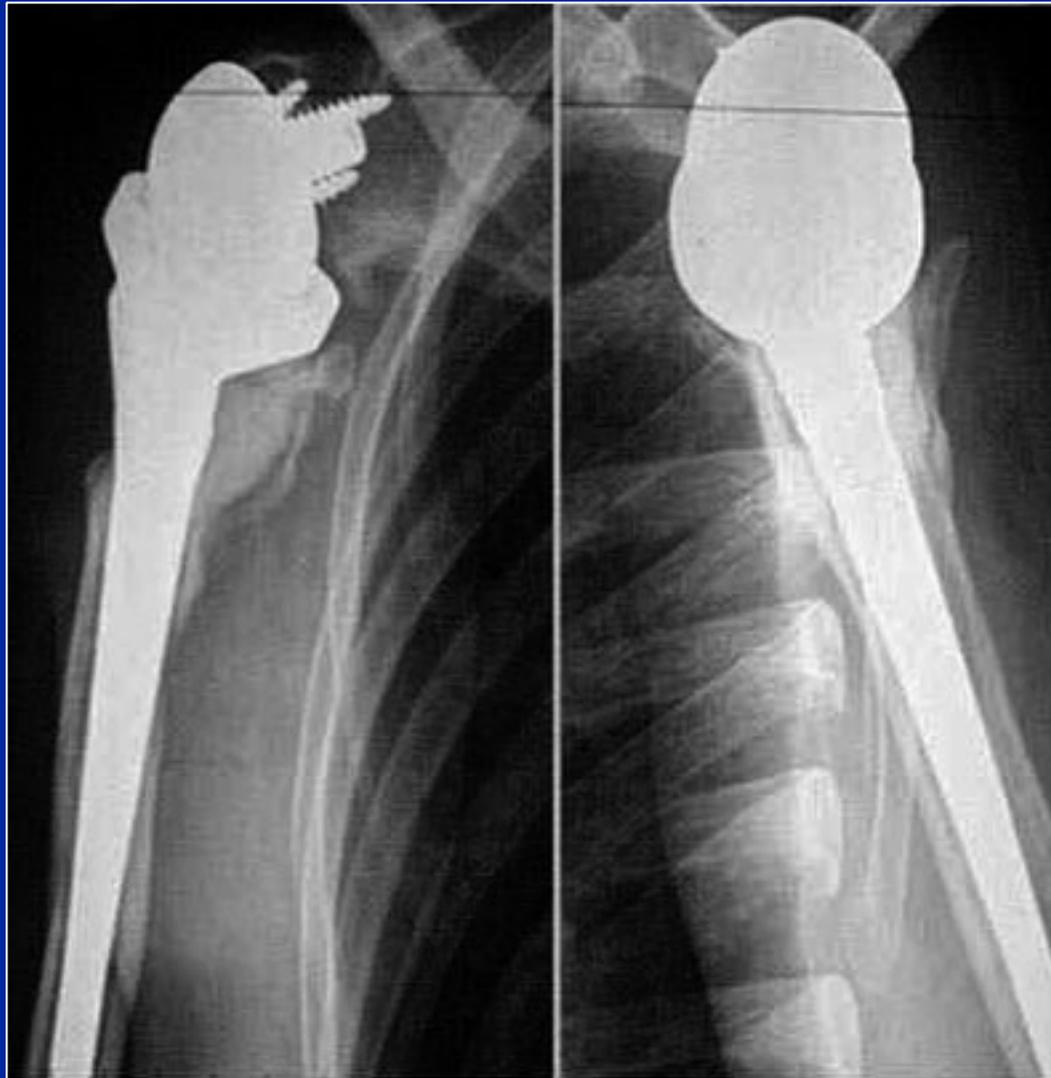

Osteonecrosi



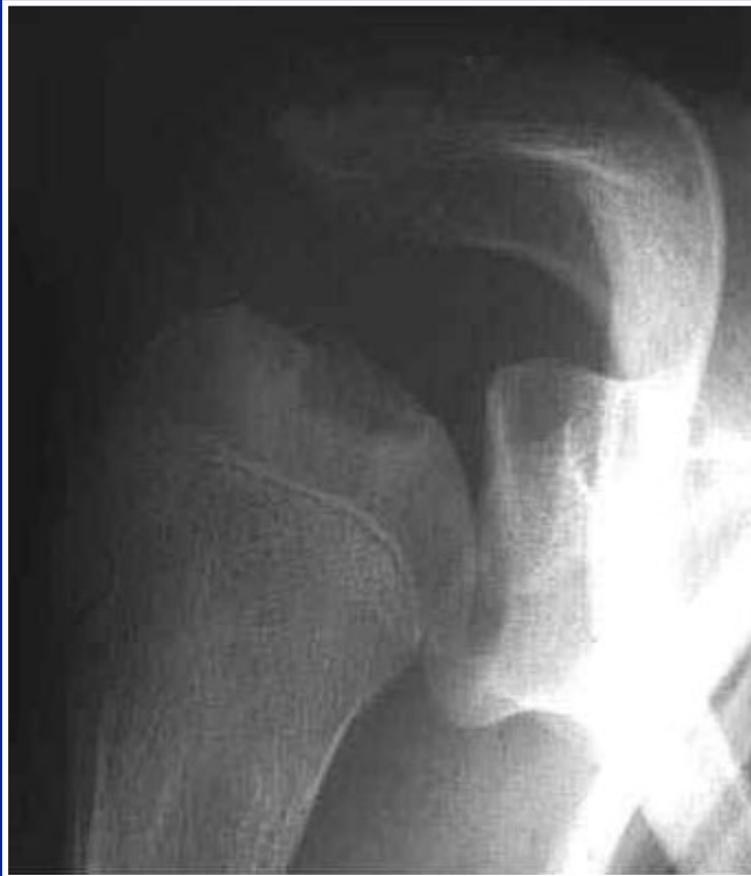

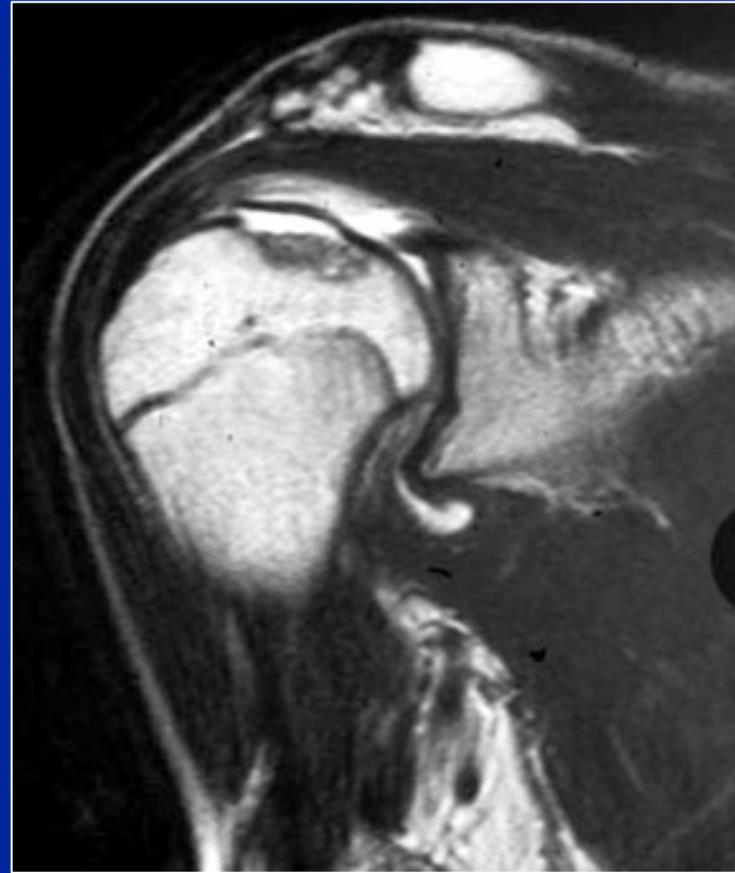

Osteonecrosi



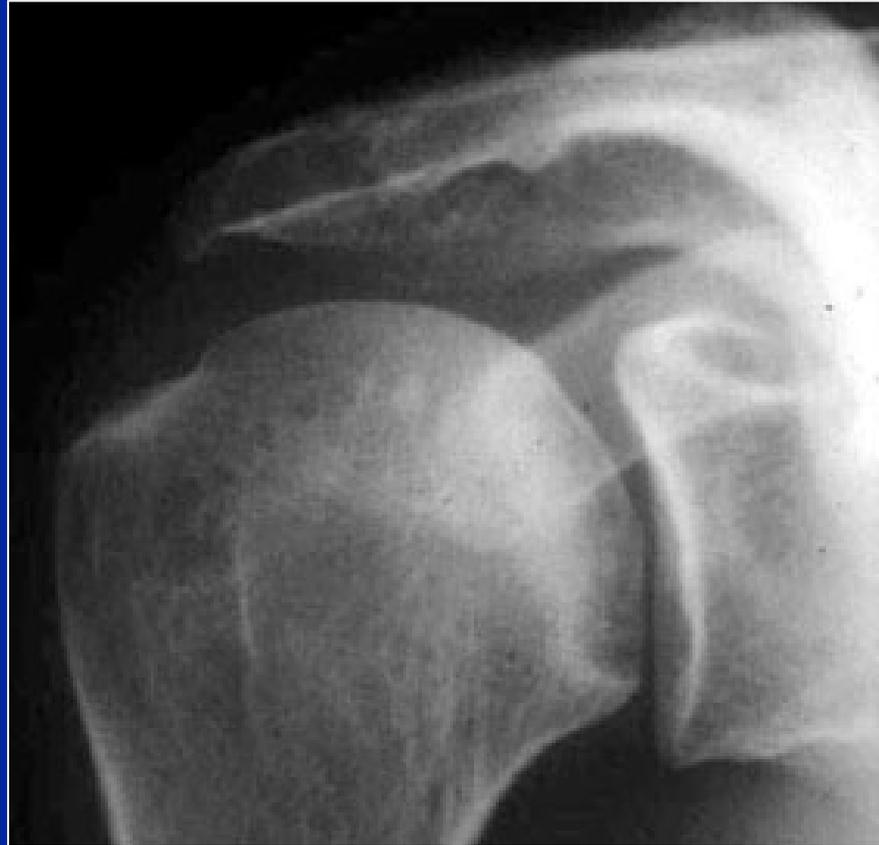

Osteonecrosi



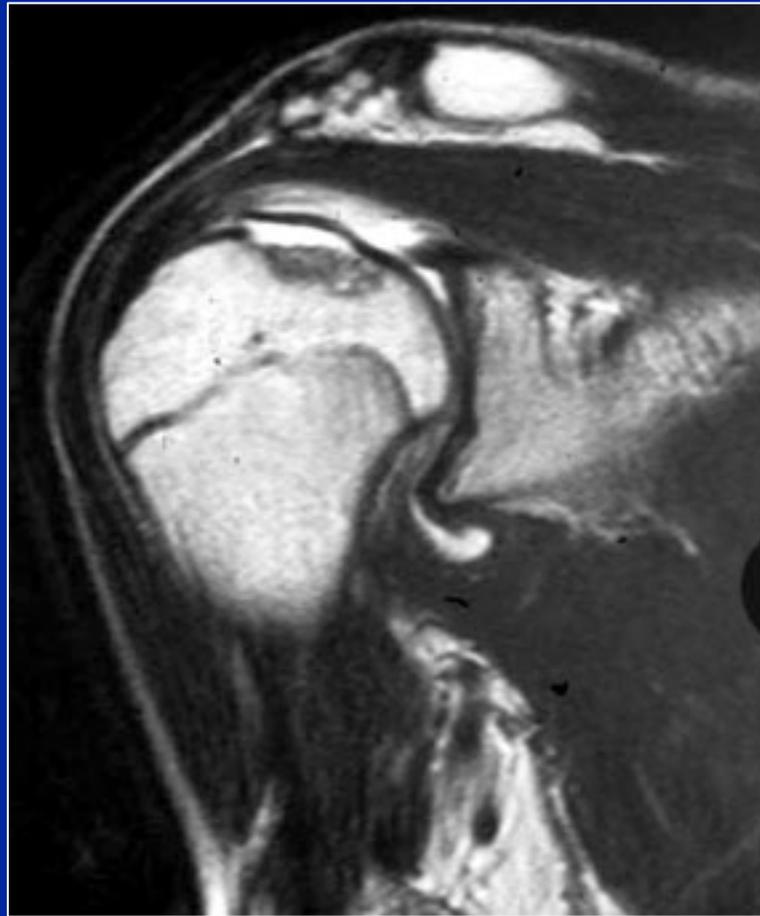

Necrosi della testa omerale dopo trattamento ortopedico di una frattura



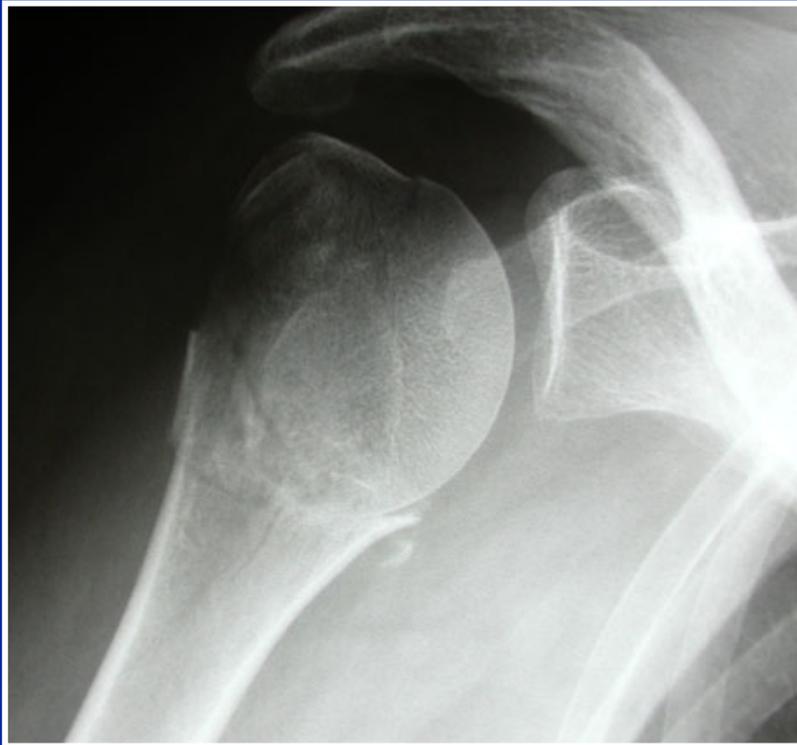

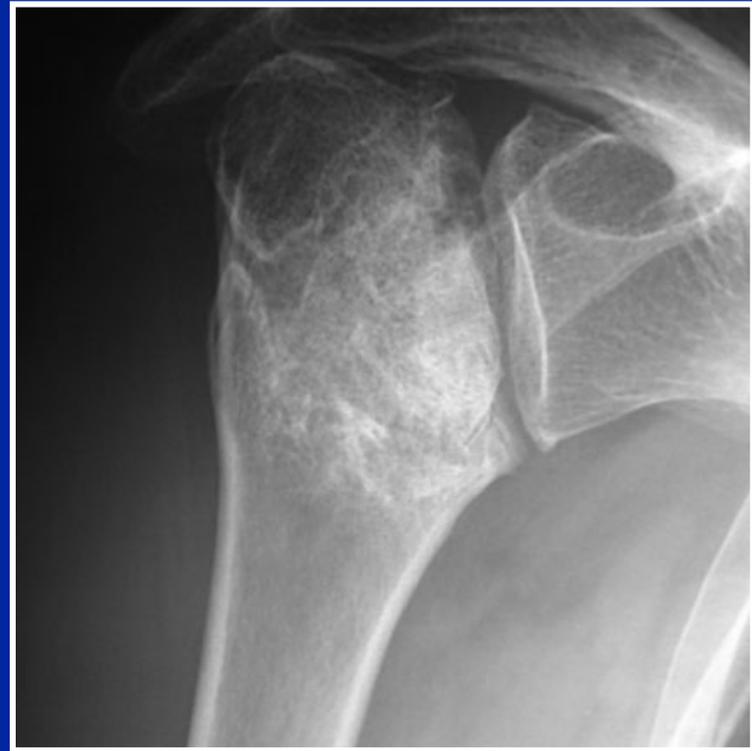

www.fisiokinesiterapia.biz