La Rizoartrosi

www.fisiokinesiterapia.biz



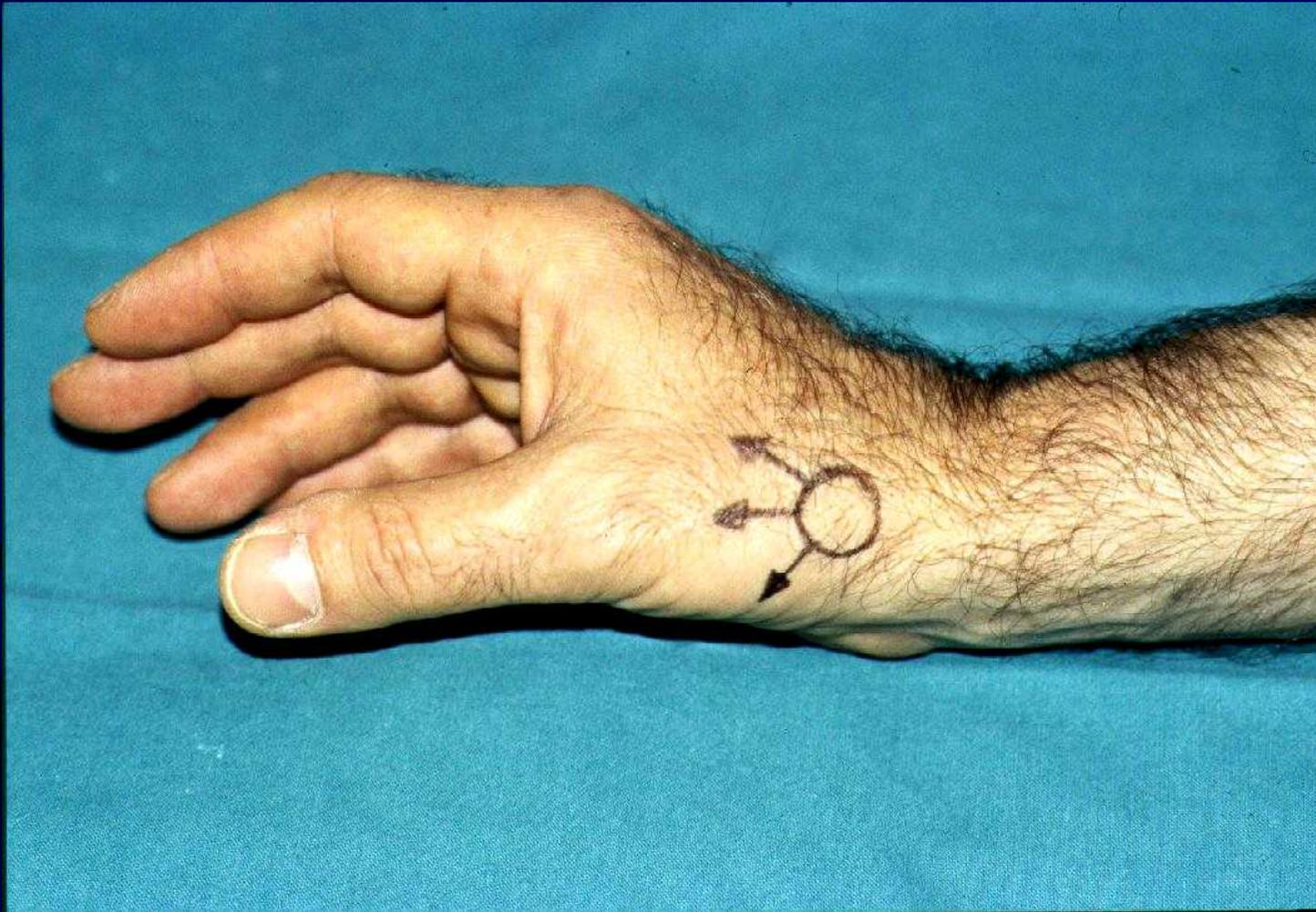

www.fisiokinesiterapia.biz



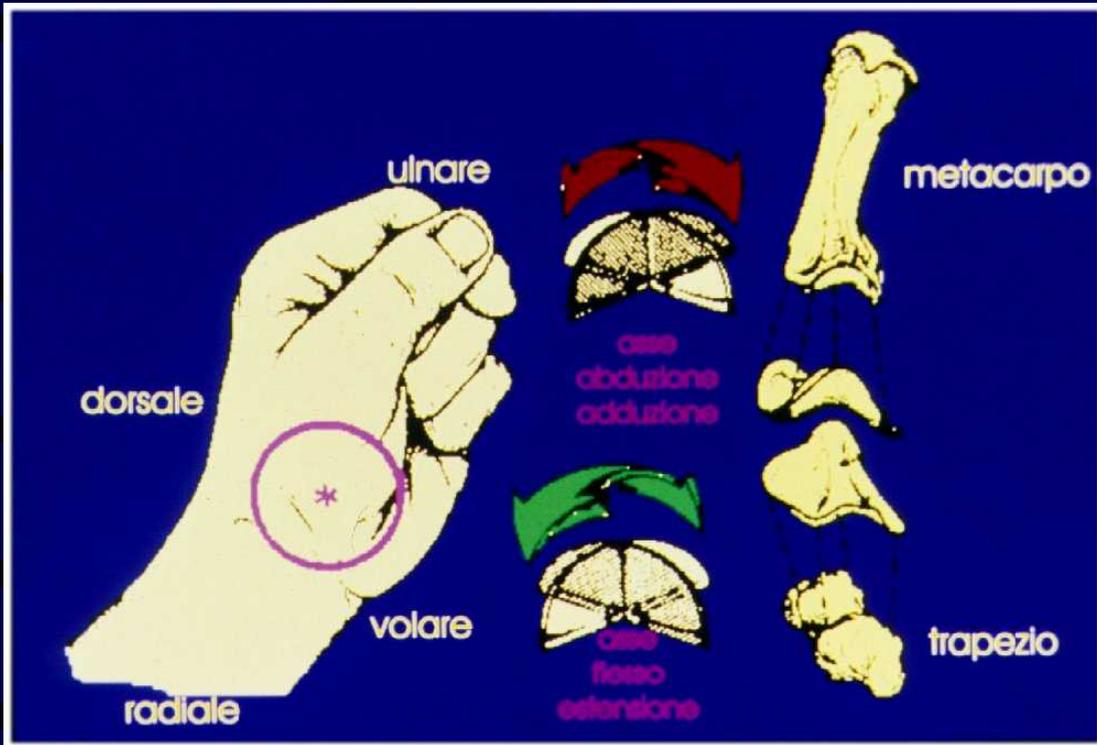

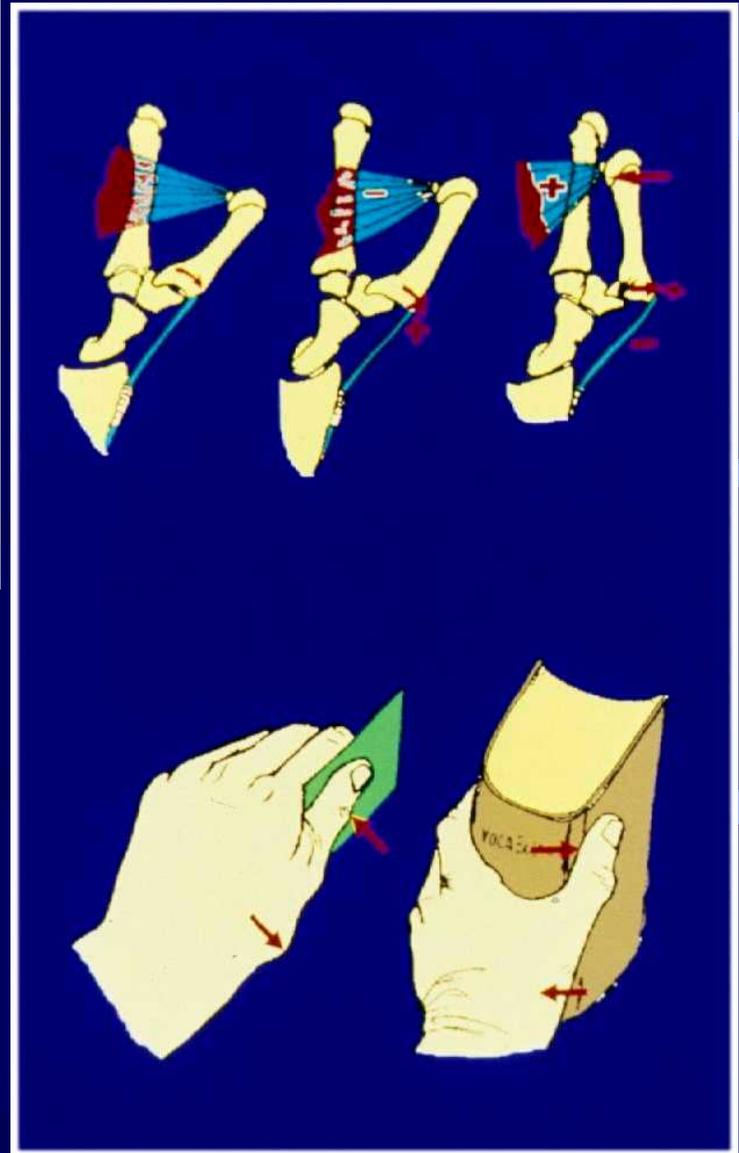

Stadi Radiografici (Dellon)



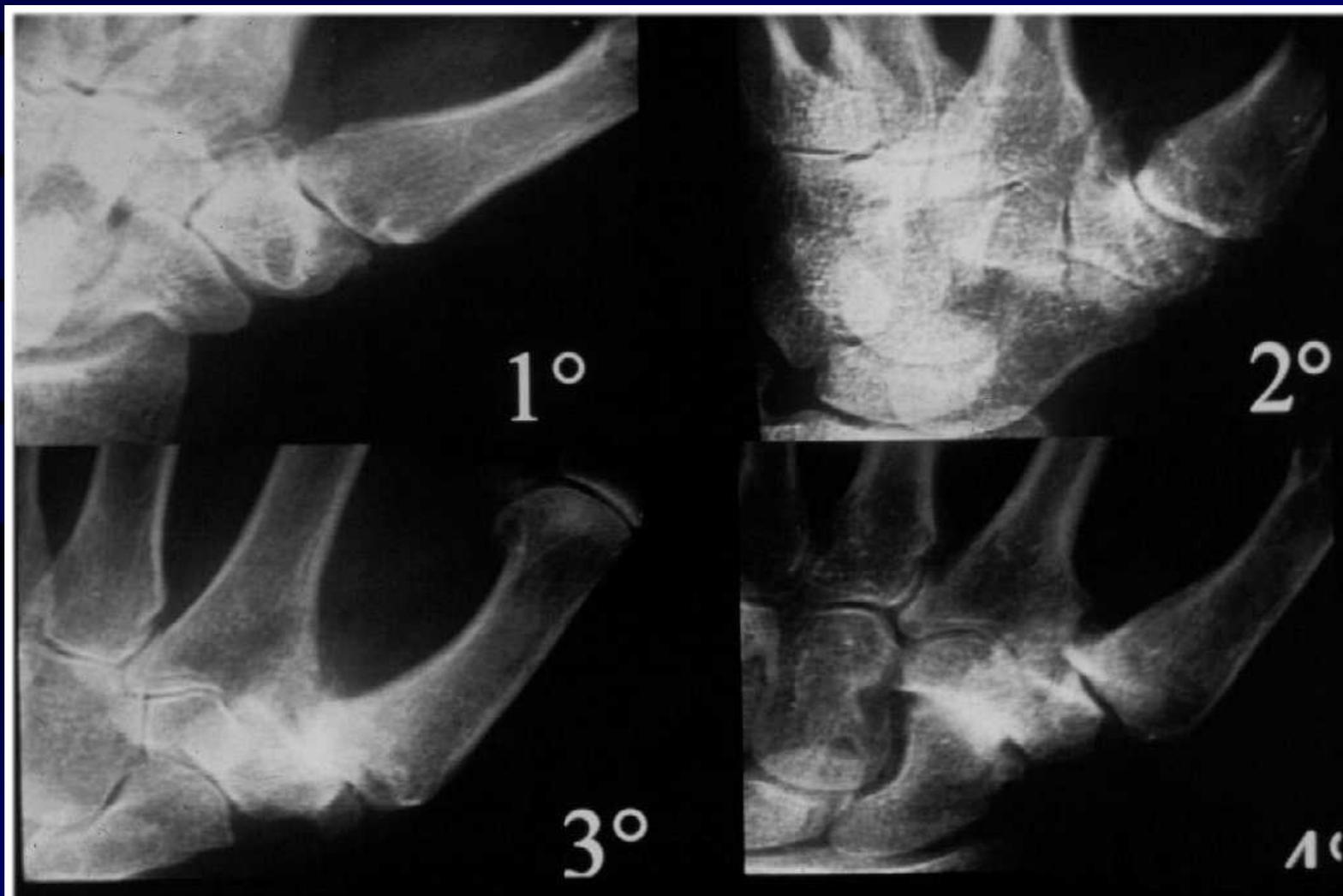

Infiltrazioni ? !

L'immobilizzazione



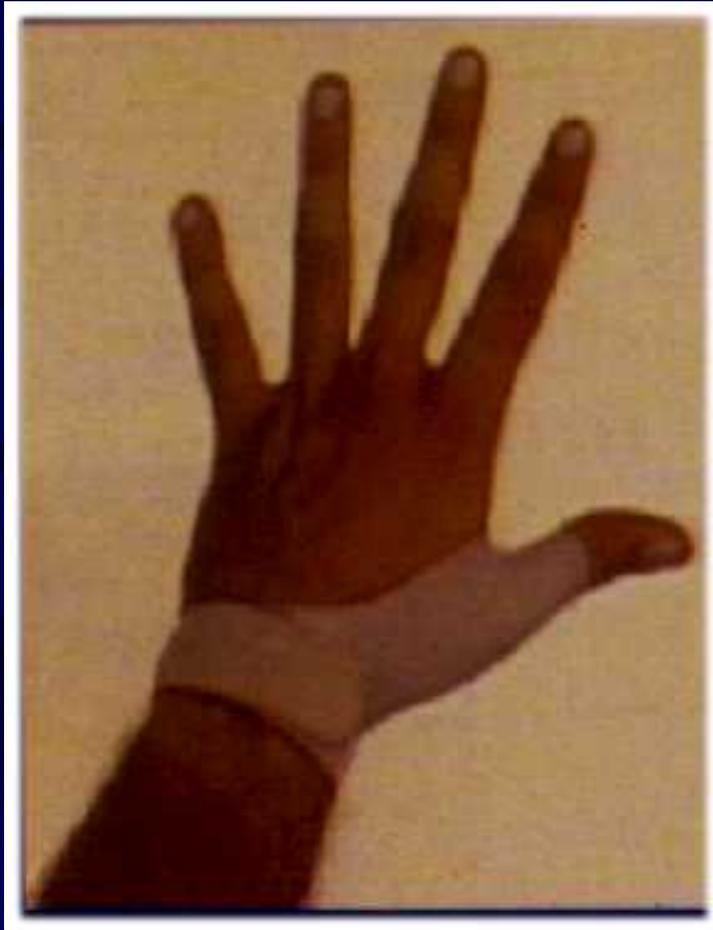

Indicazioni Chirurgiche

STADIO 1	Stabilizzazione	Brunelli Littler, Cho
STADIO 2 - 3	Artrodesi Protesi Artroplastiche	
STADIO 4	Artroplastiche Protesi	Weilby







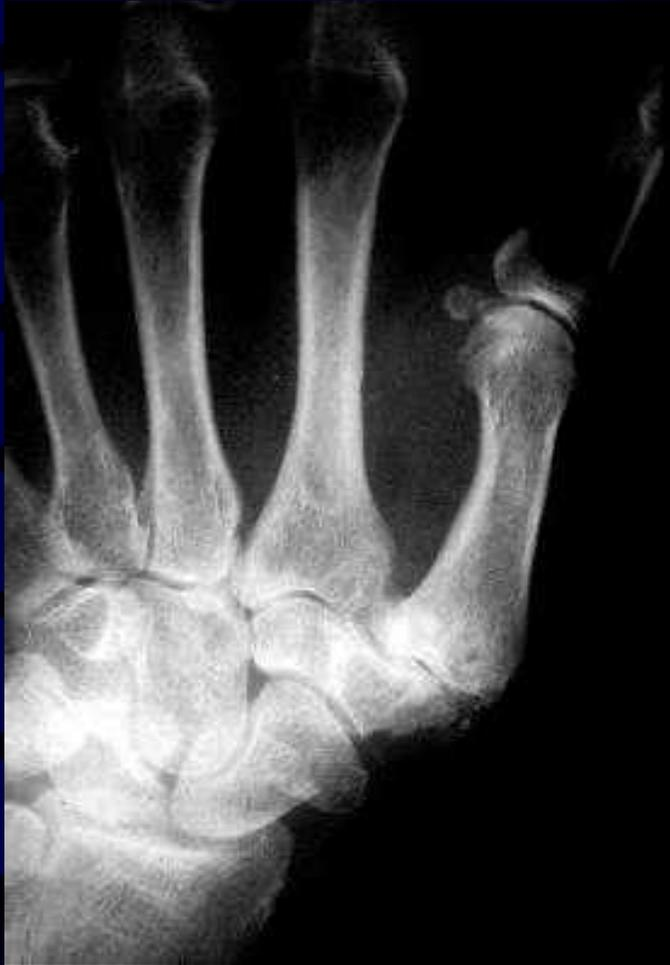

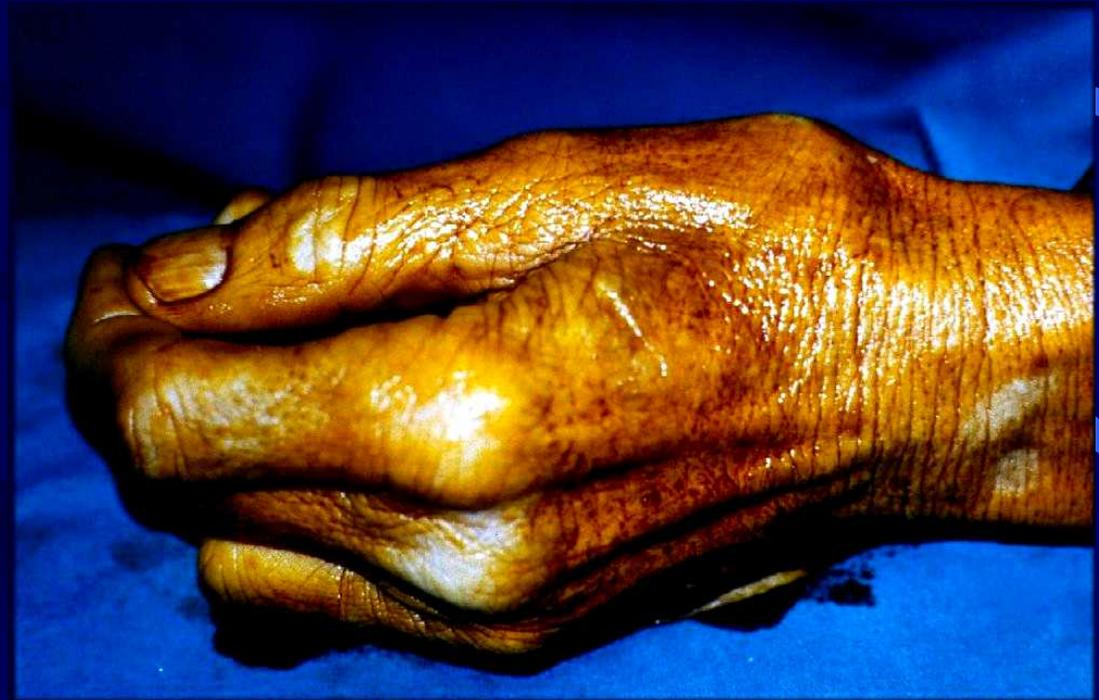

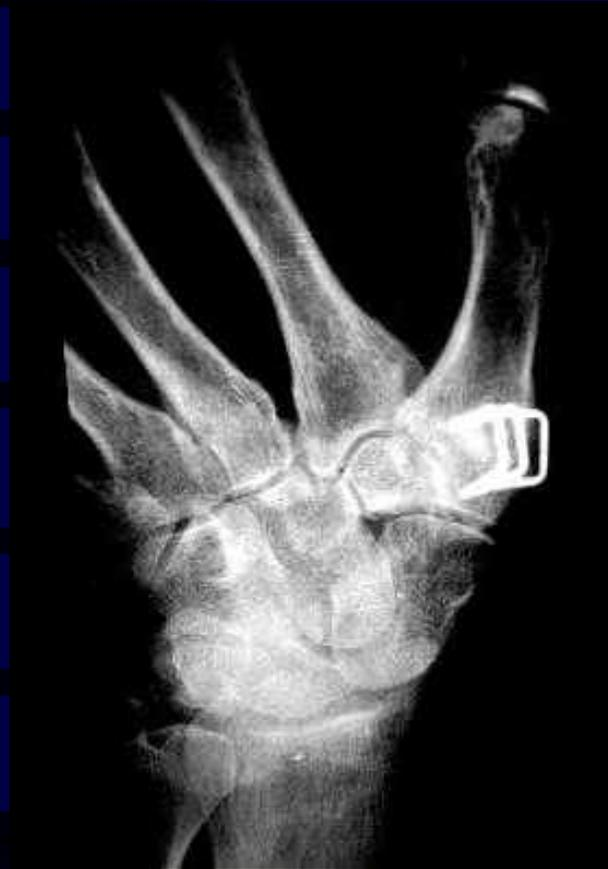

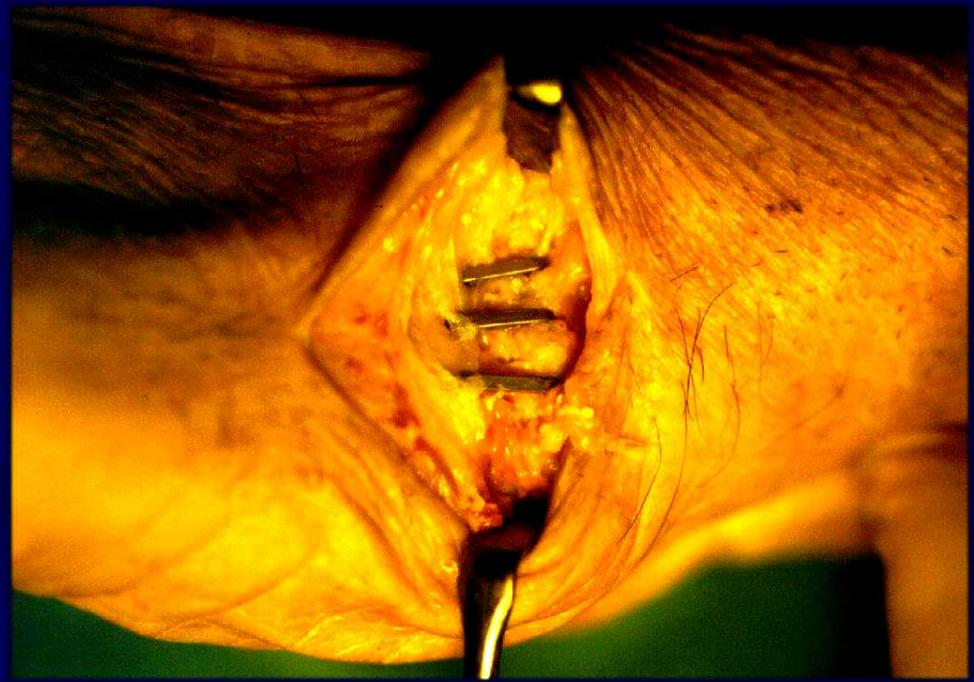

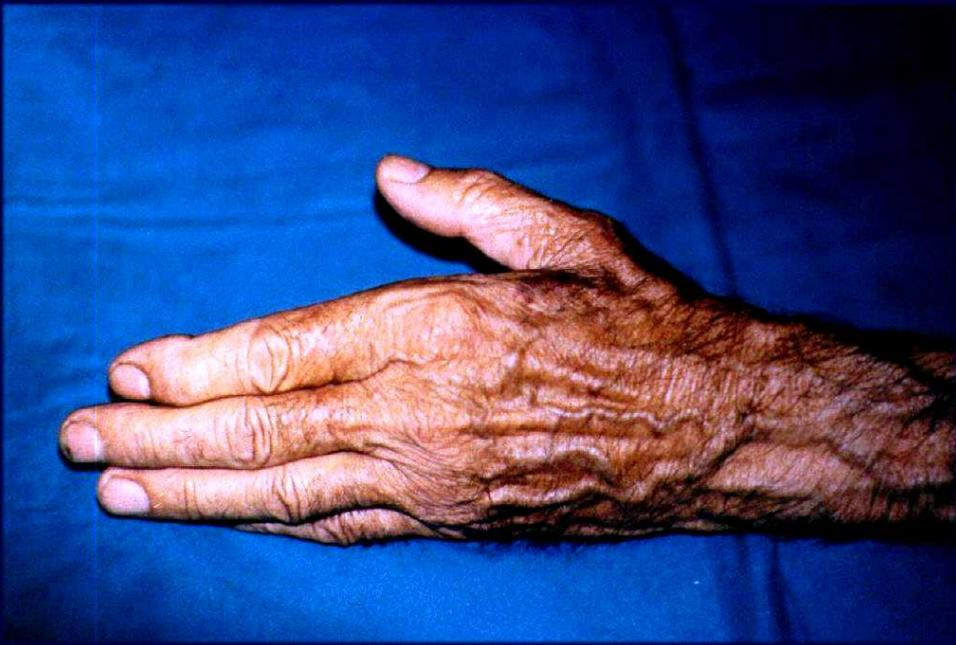

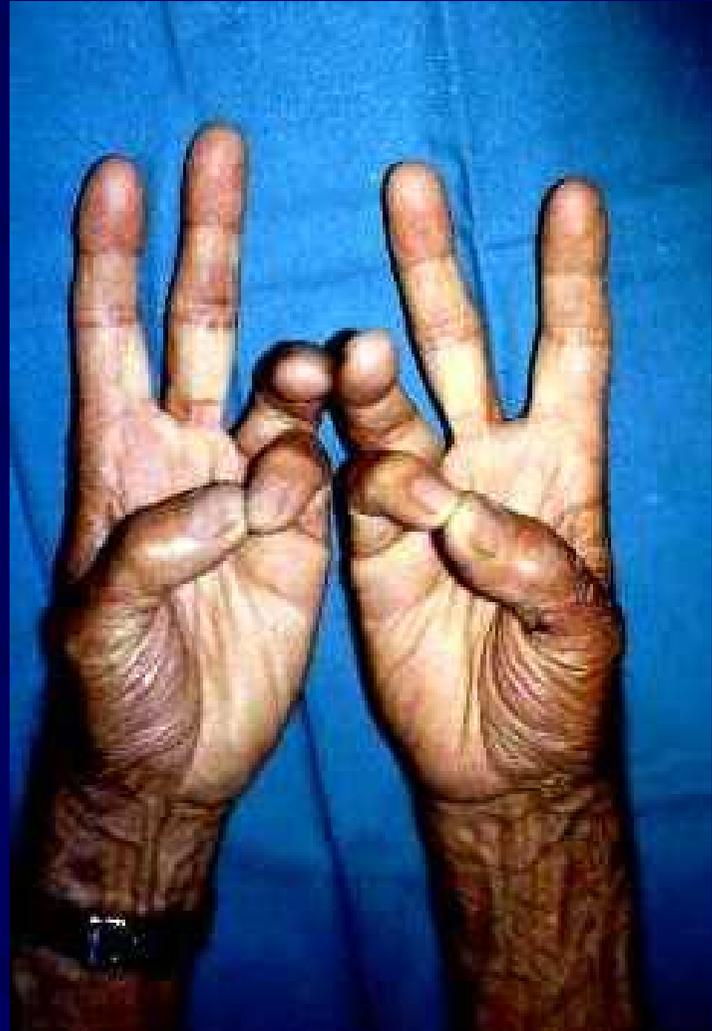

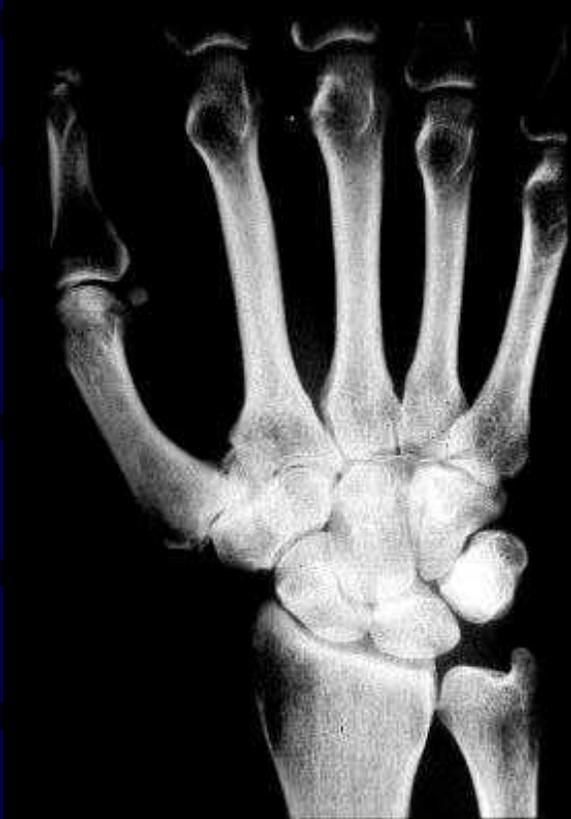

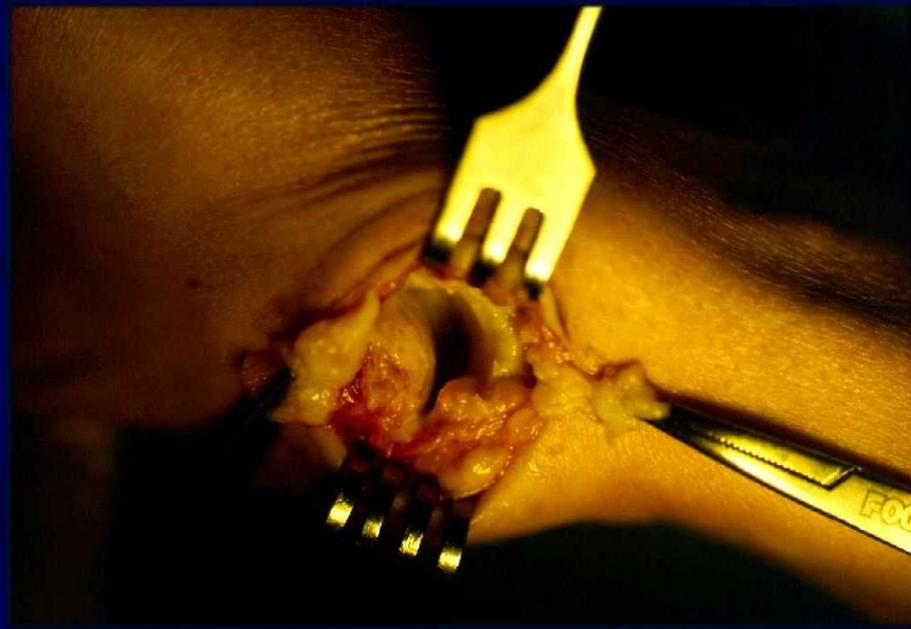

www.fisiokinesiterapia.biz



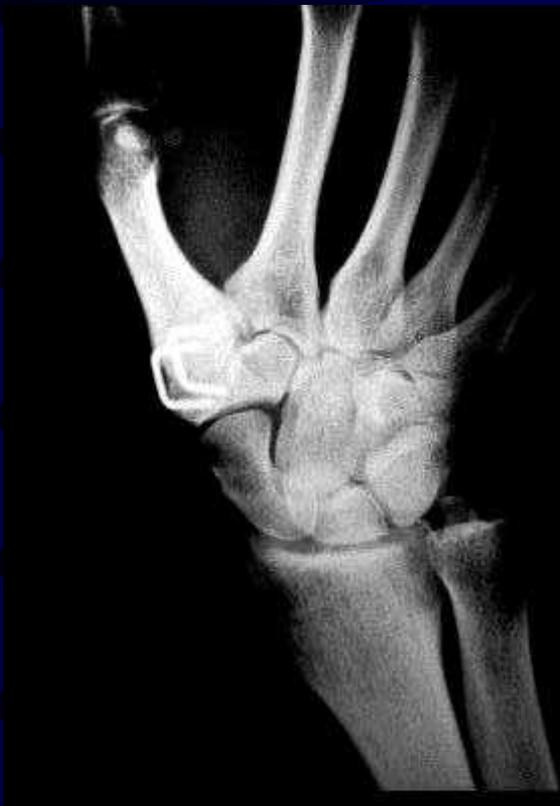

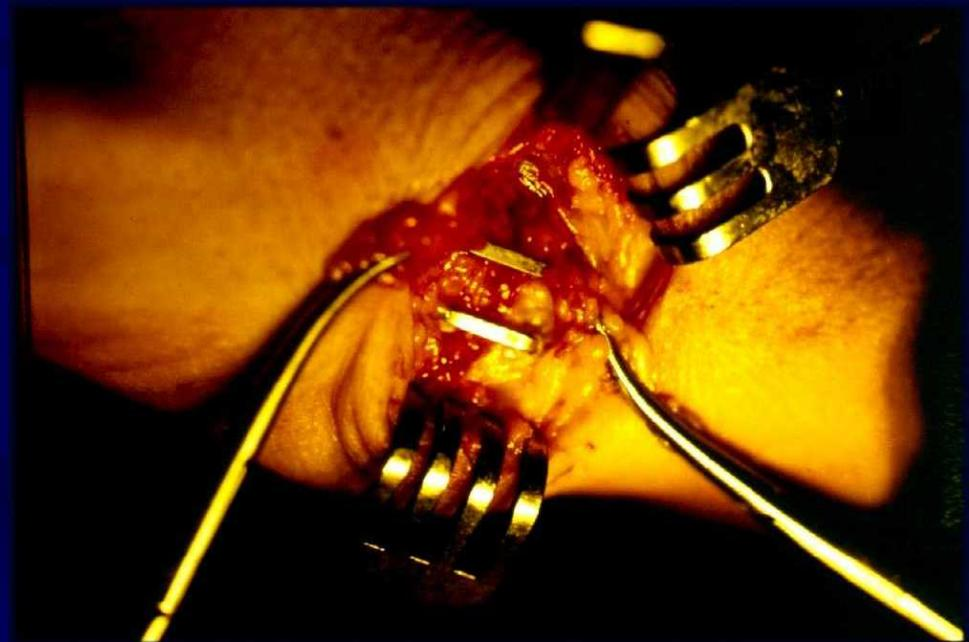

INTERVENTO DI WEILBY (1978)

FLESSORE
RADIALE
CARPO



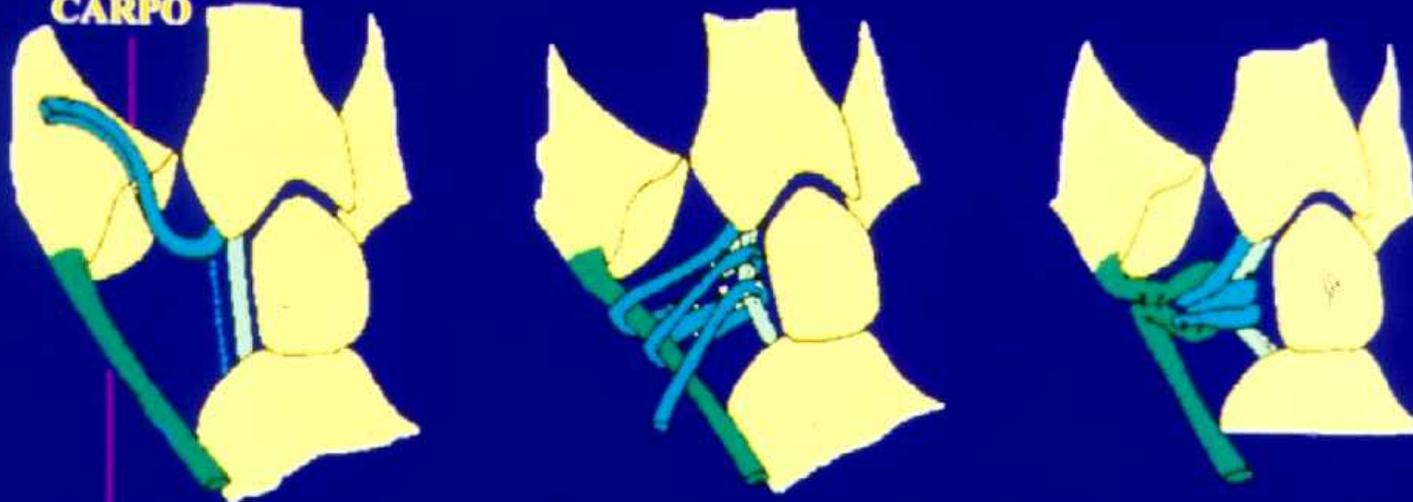

ABDUTTORE
LUNGO
POLLICE

www.fisiokinesiterapia.biz

LE PROTESI



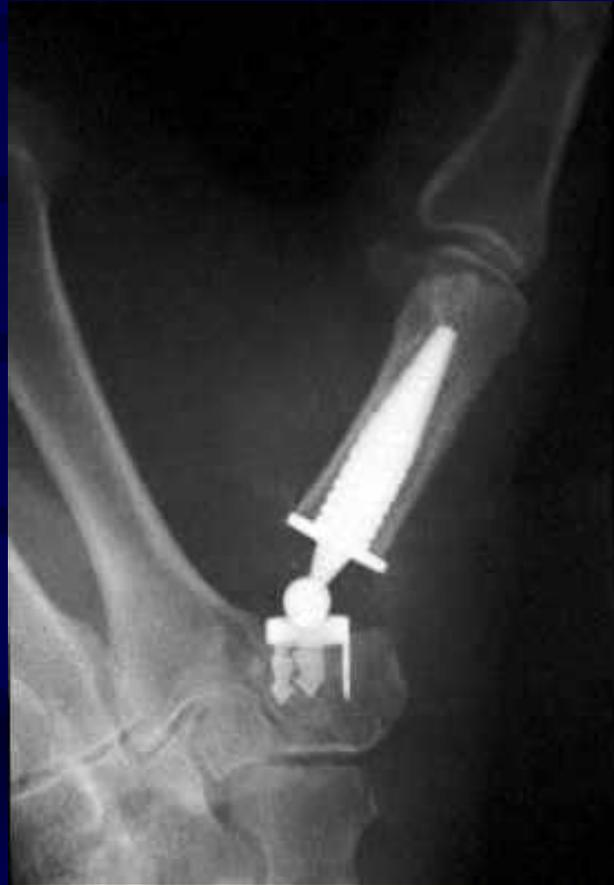

www.fisiokinesiterapia.biz