AP RIGHT HIP

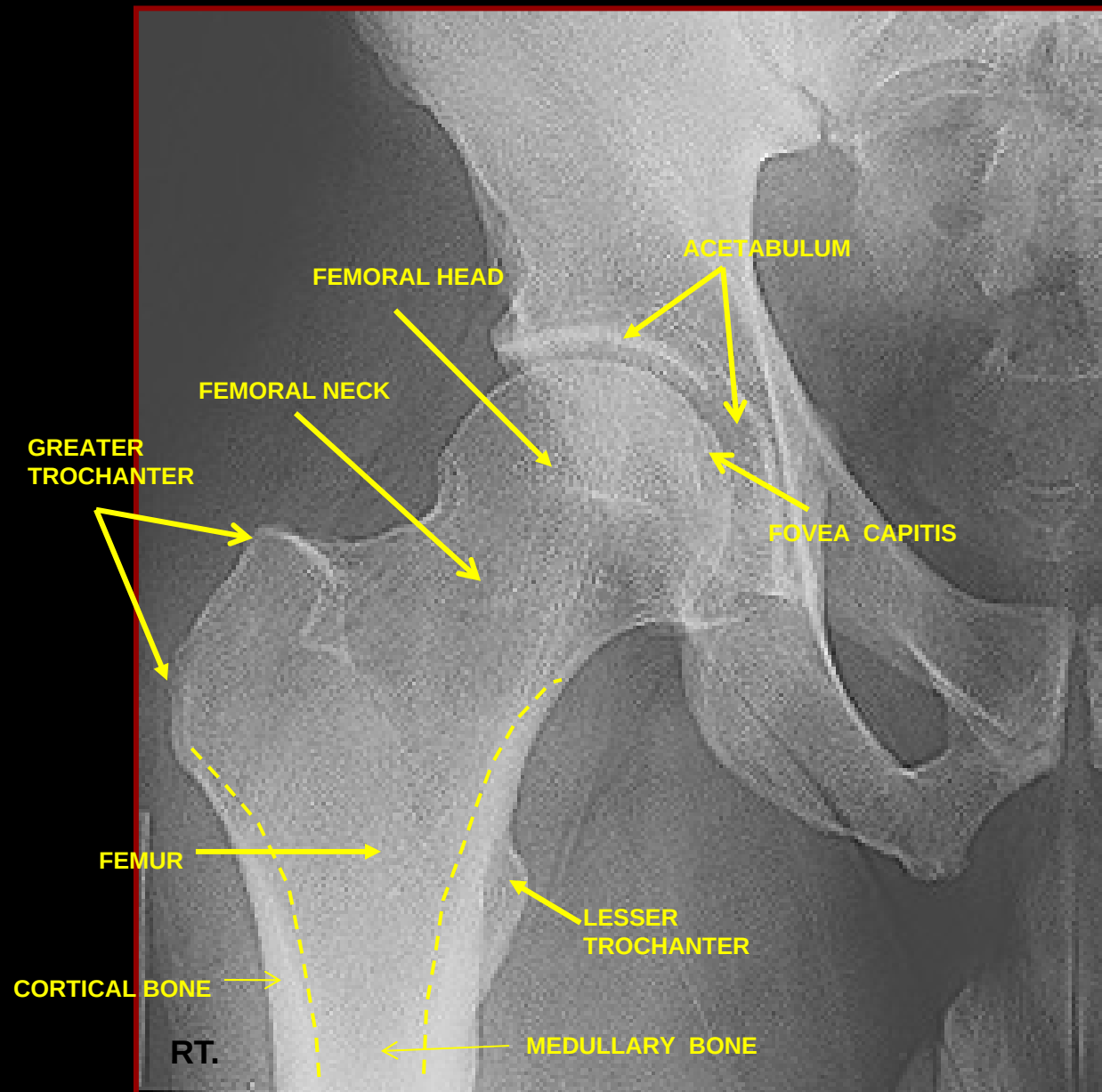

AP VIEW

CORONAL MRI



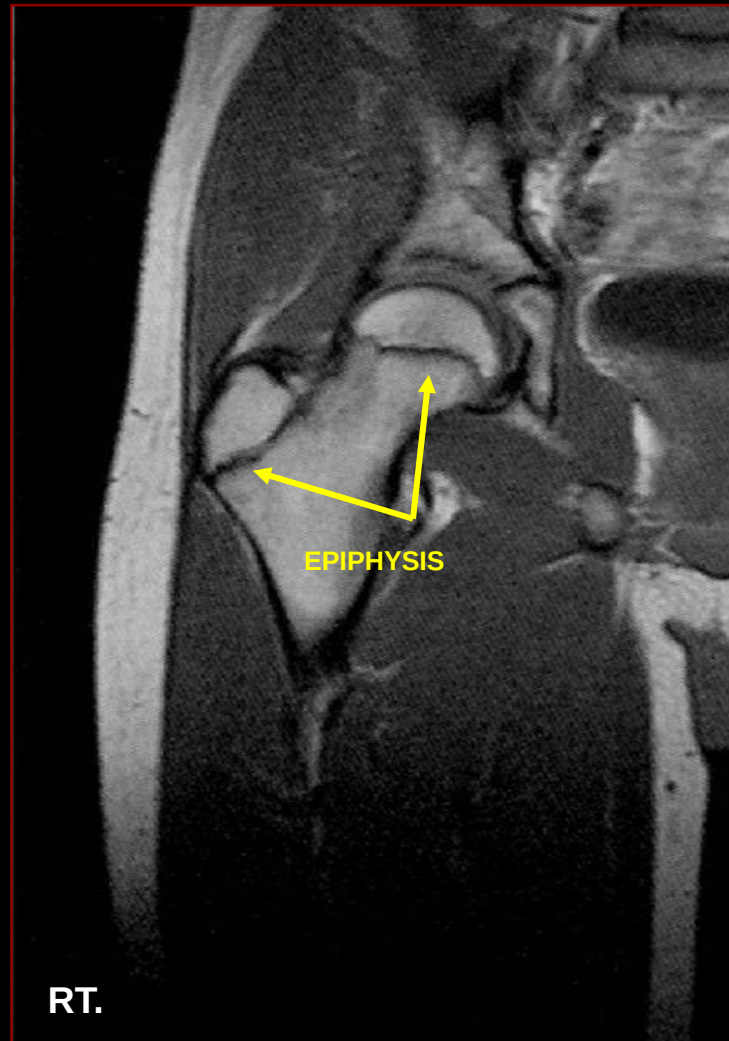

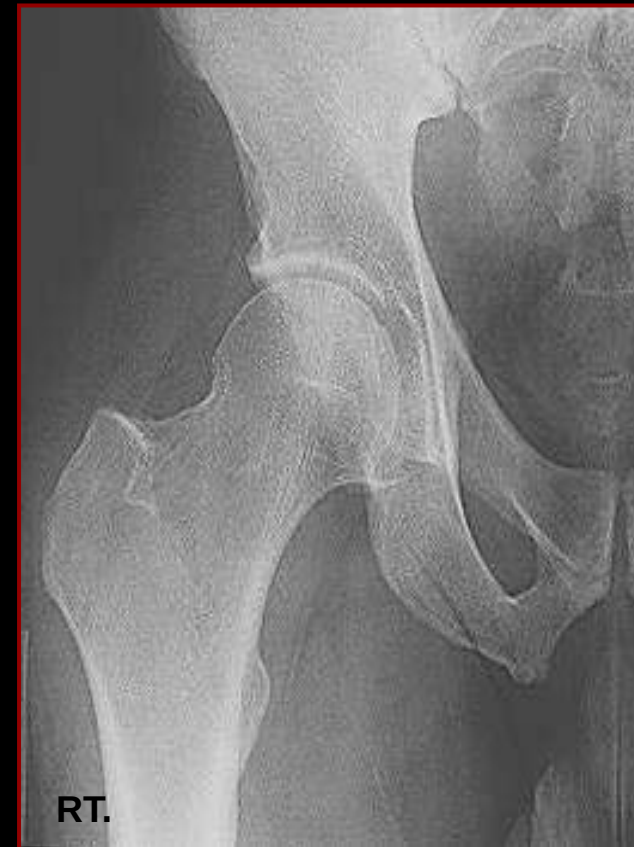

AP KNEE



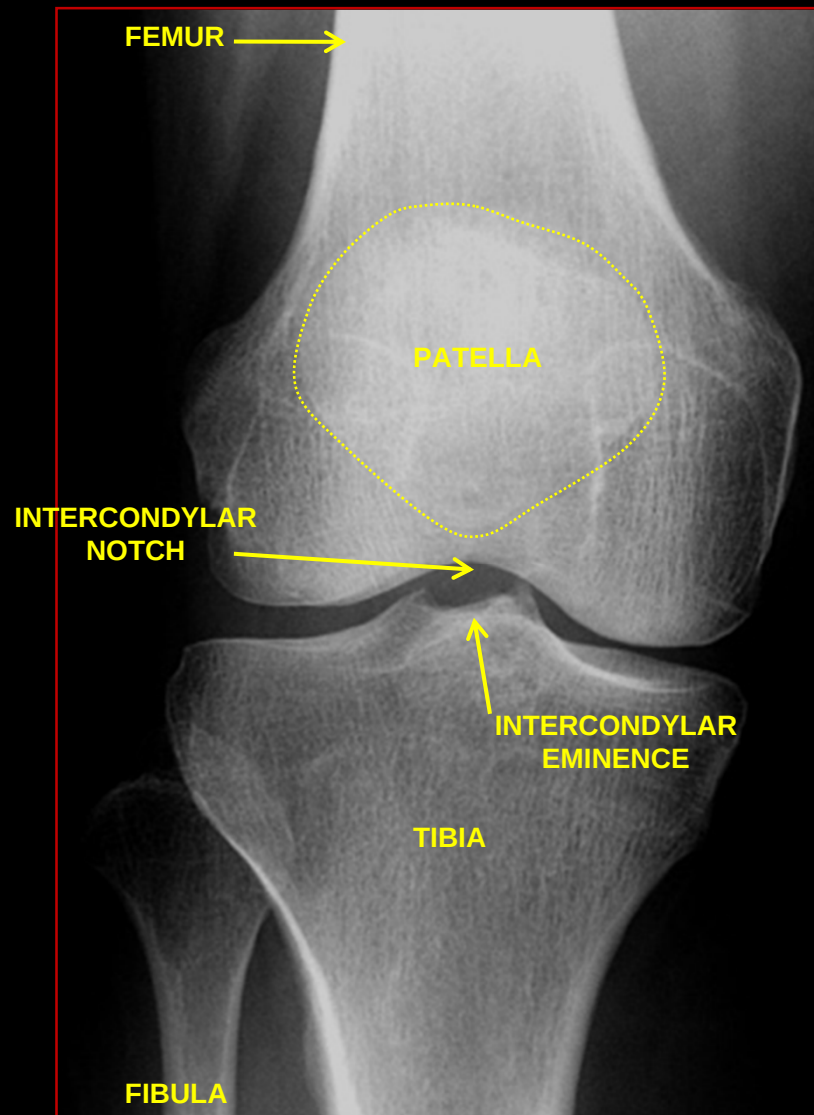

LATERAL KNEE



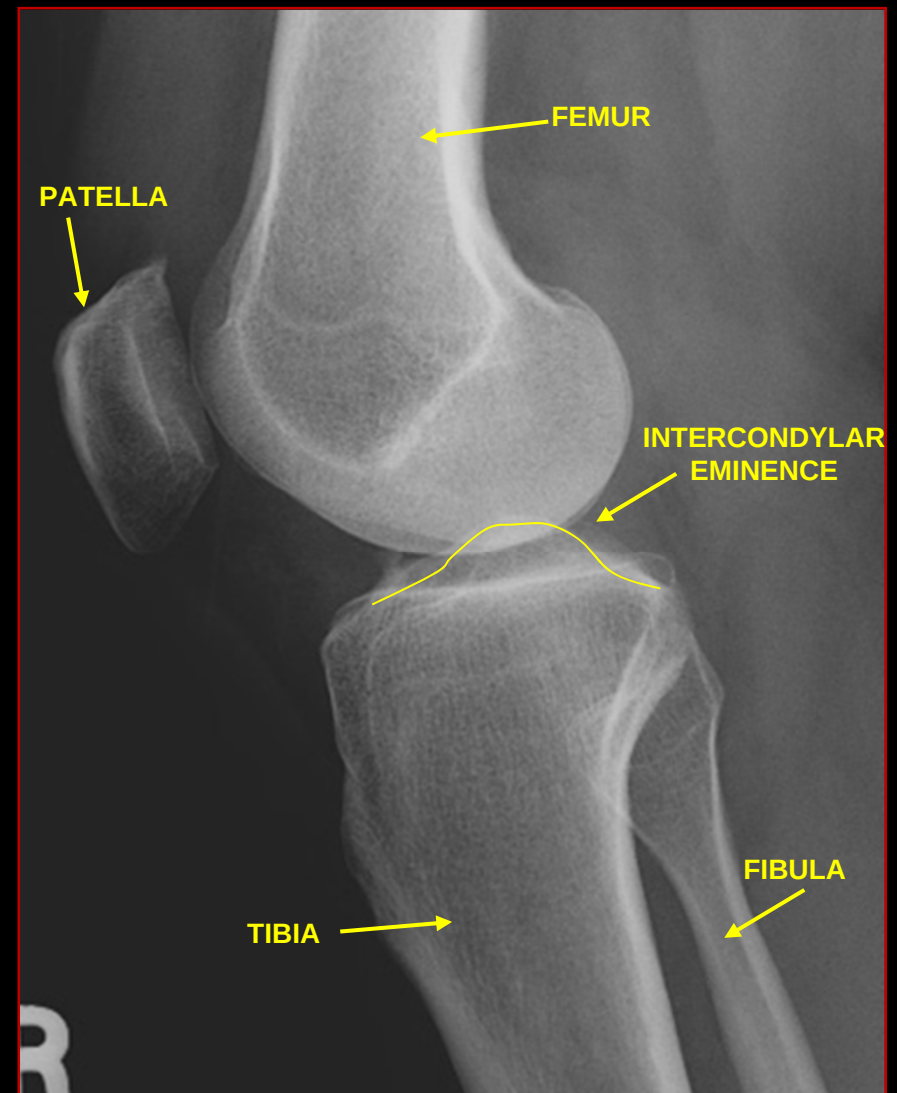

SUNRISE VIEW OF THE PATELLA



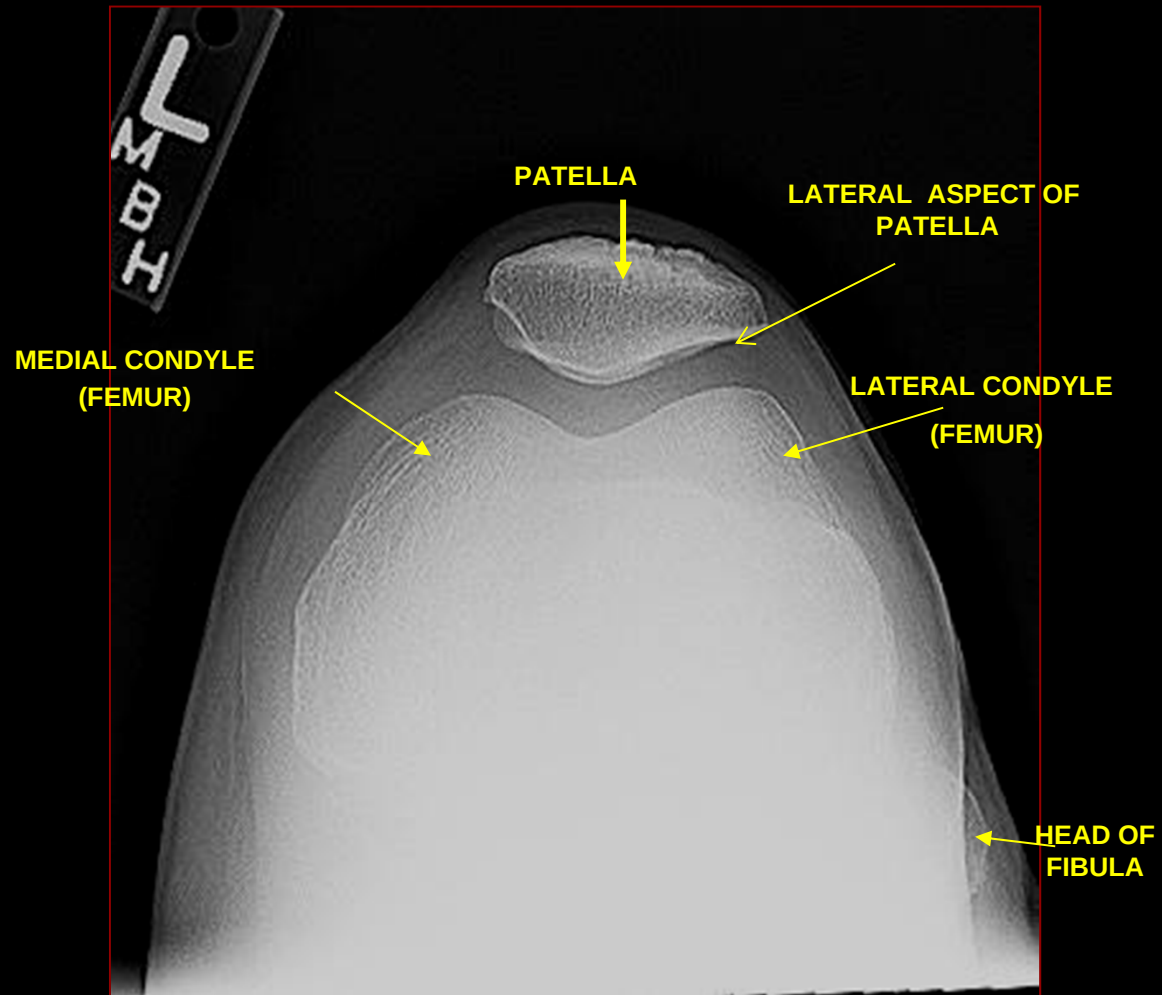

MR OF KNEE



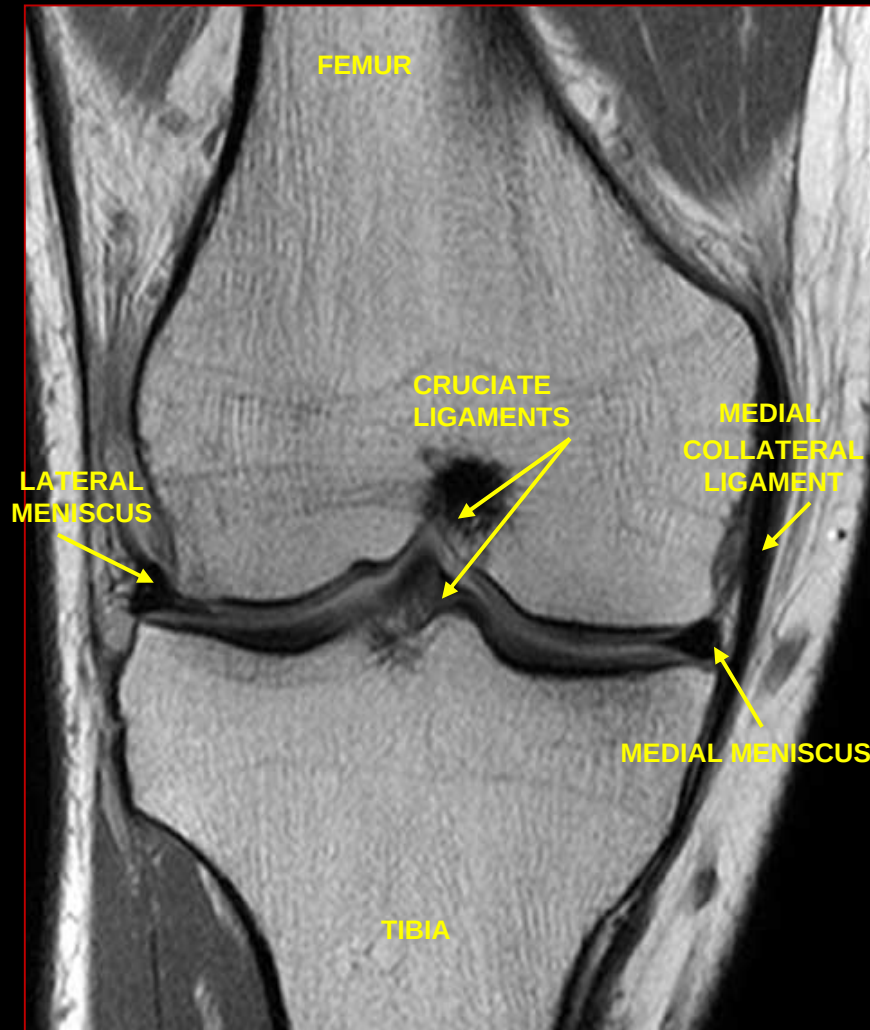

CORONAL

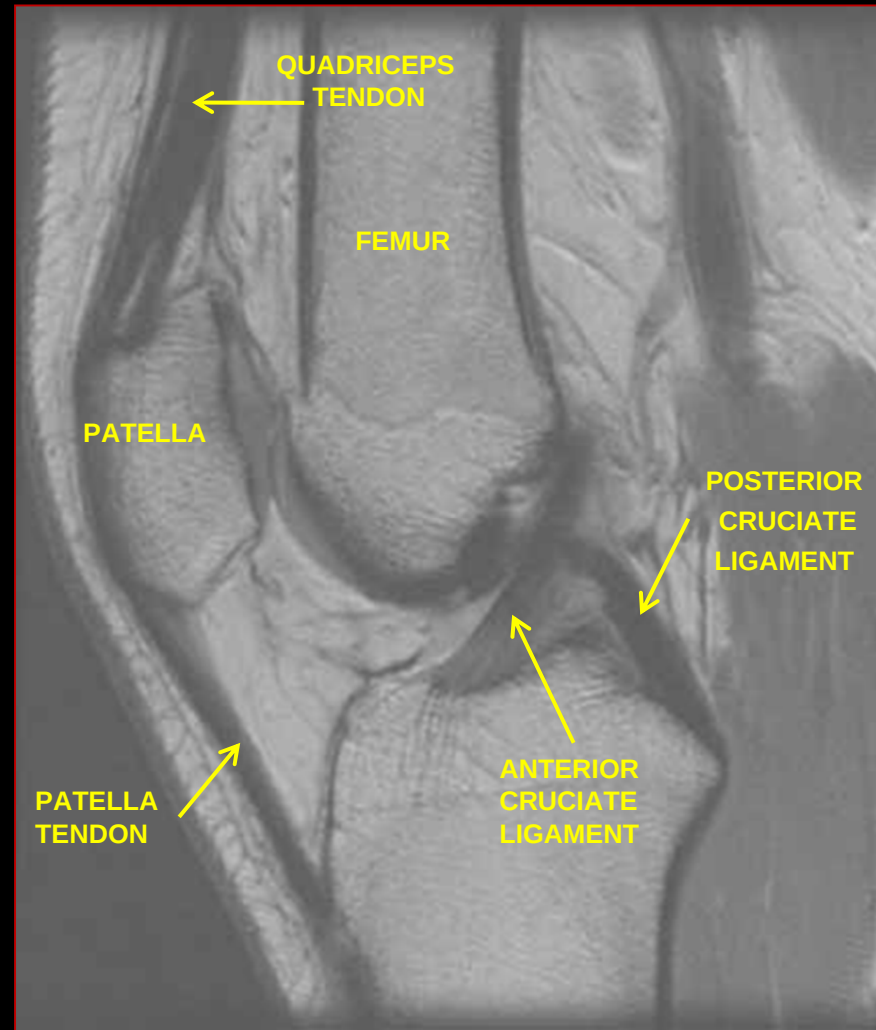

SAGITTAL
MID JOINT

CRUCIATE LIGAMENTS



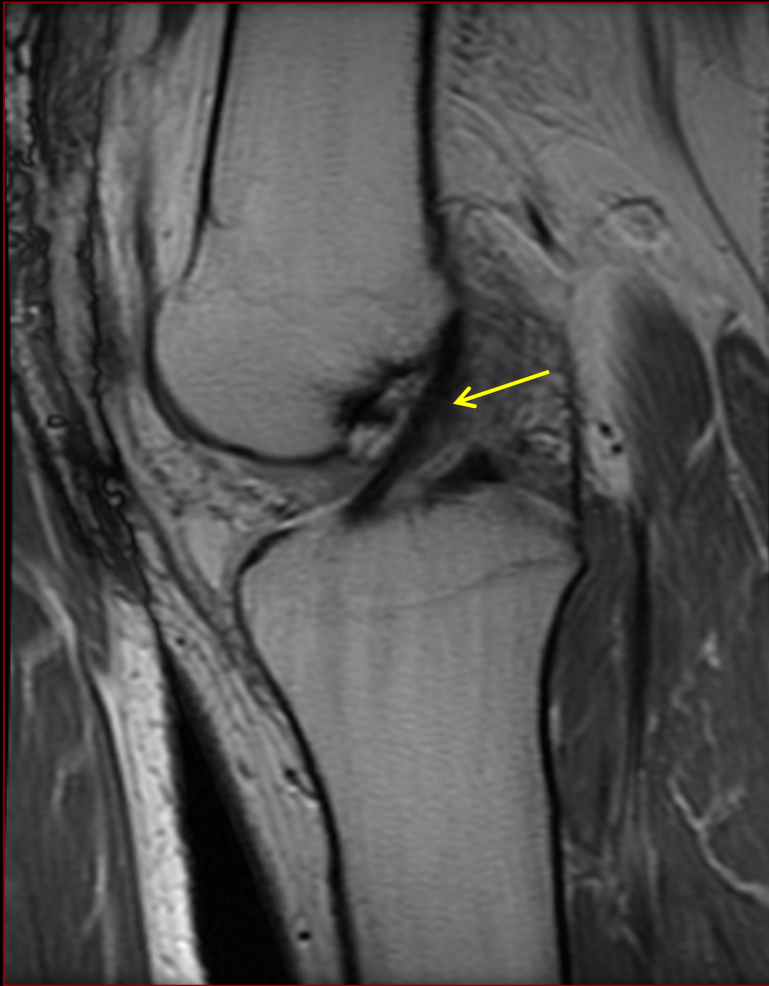

ANTERIOR



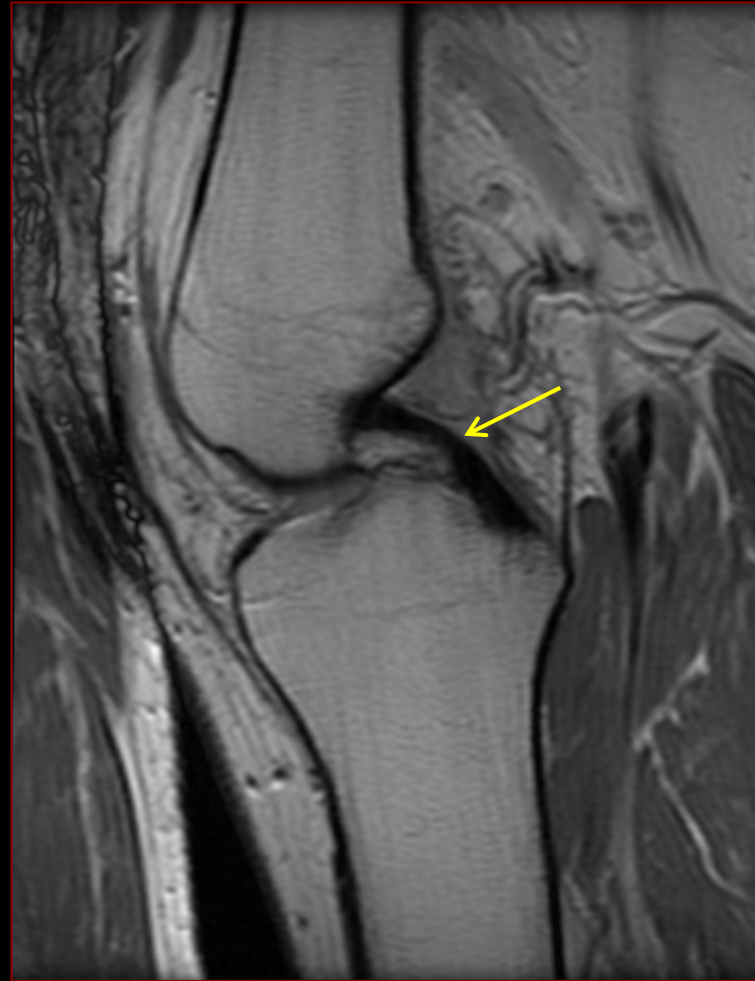

POSTERIOR

MR KNEE

LATERAL

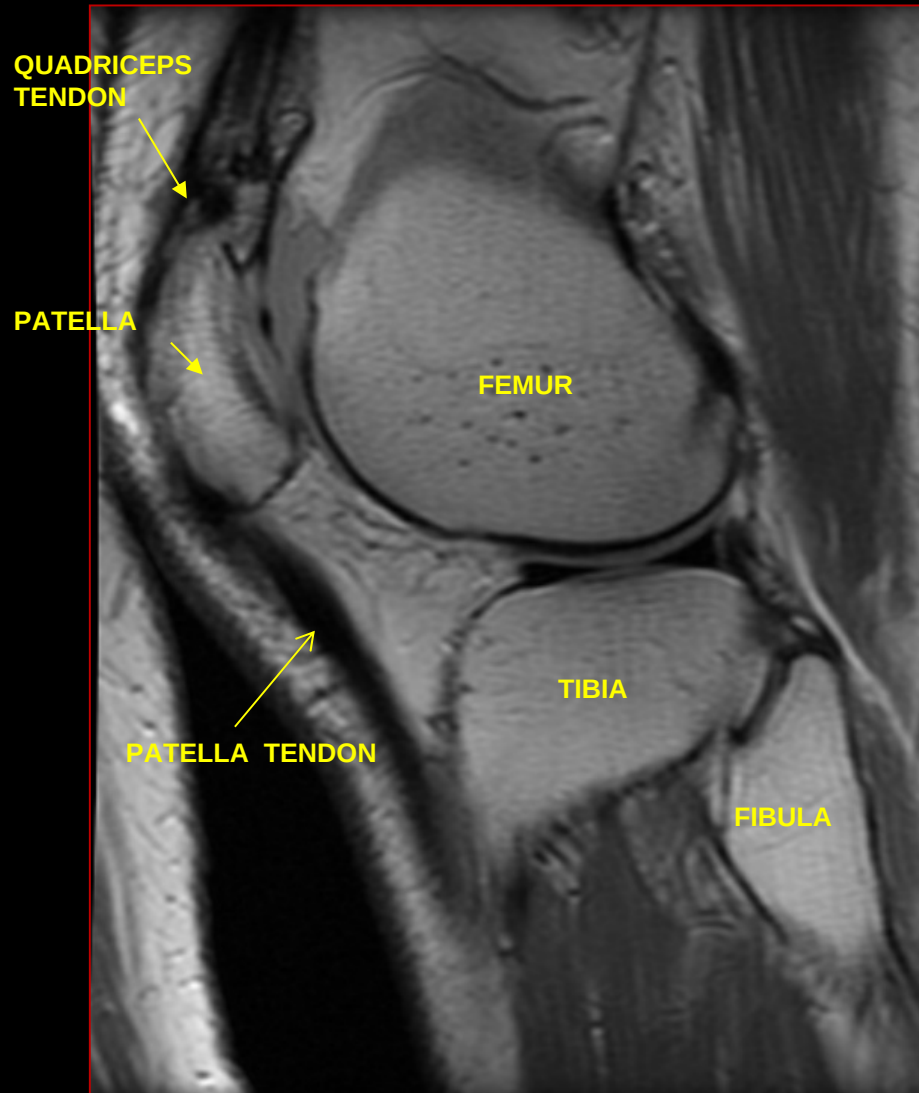

MORE LATERAL SECTION



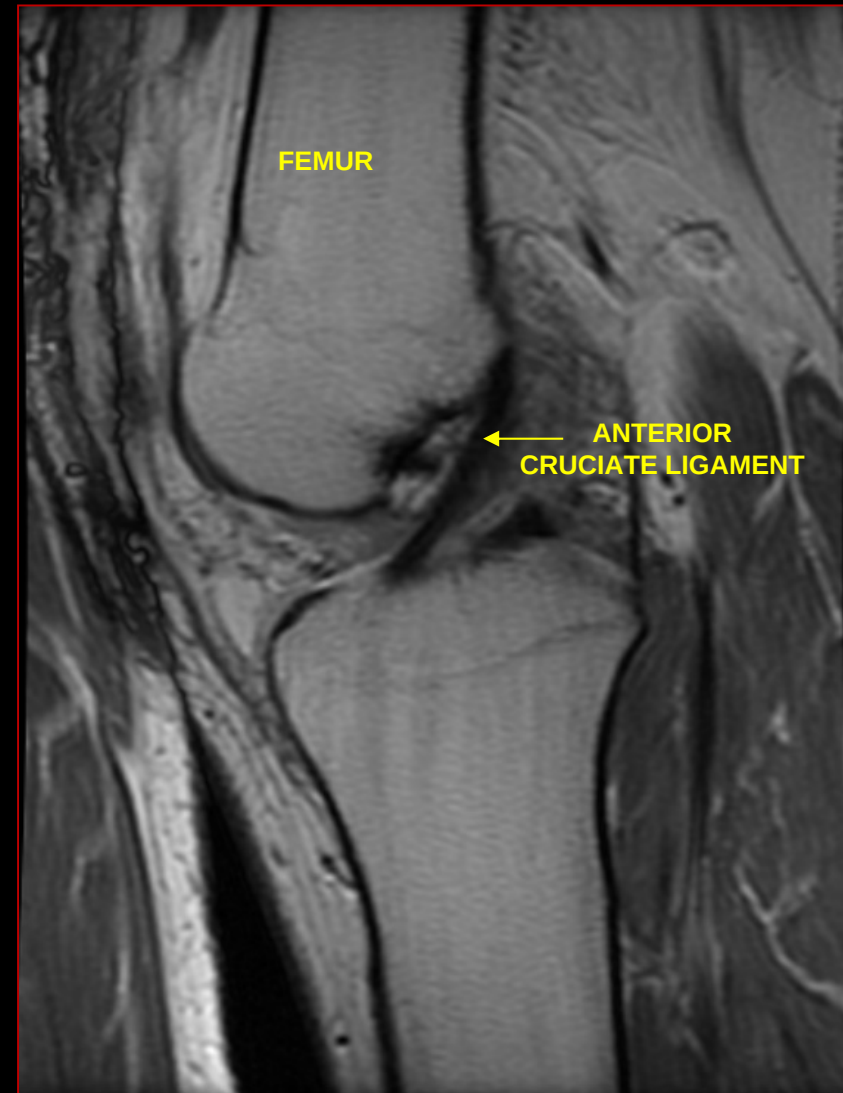

MID-JOINT

LOWER LEG



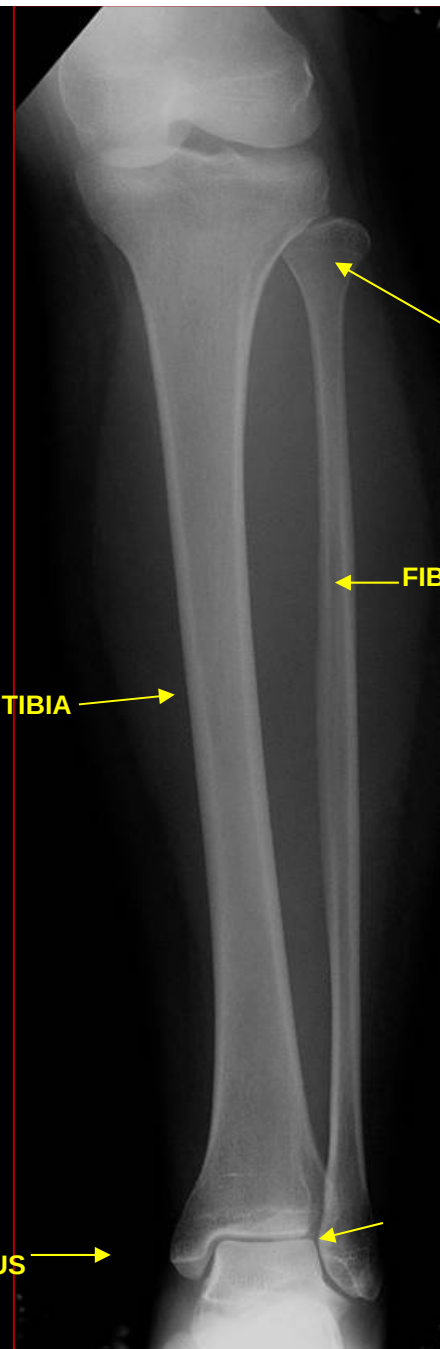

HEAD OF
FIBULA

FIBULA

TIBIA

MEDIAL
MALLEOLUS

LATERAL
MALLEOLUS

AP



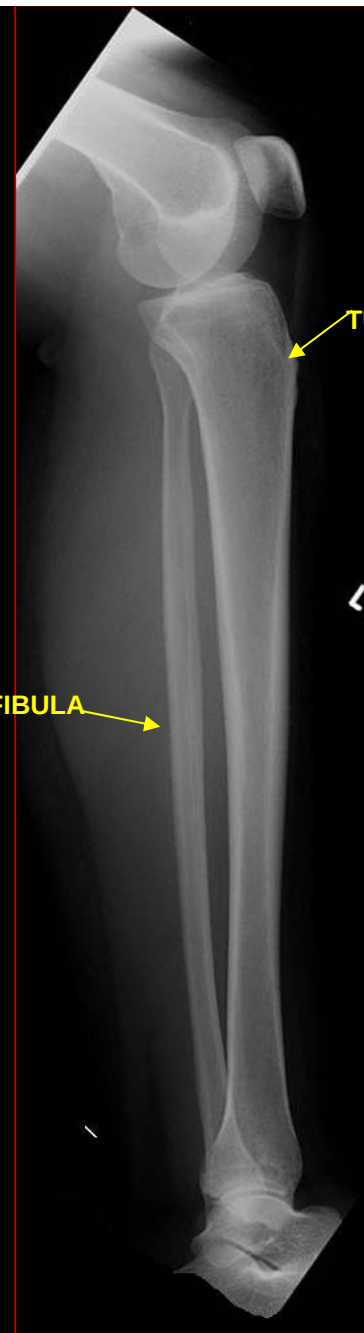

TIBIAL
TUBEROSITY

FIBULA

LATERAL

ANKLE

AP VIEW



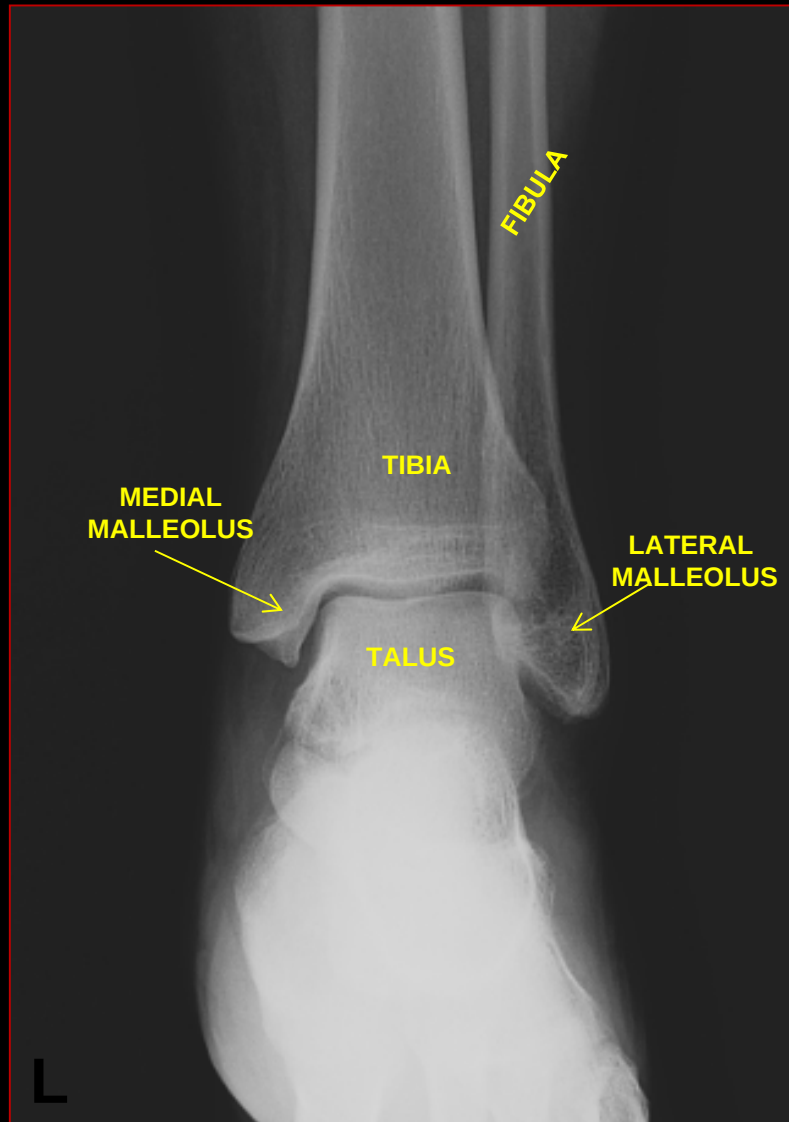

OBLIQUE VIEW

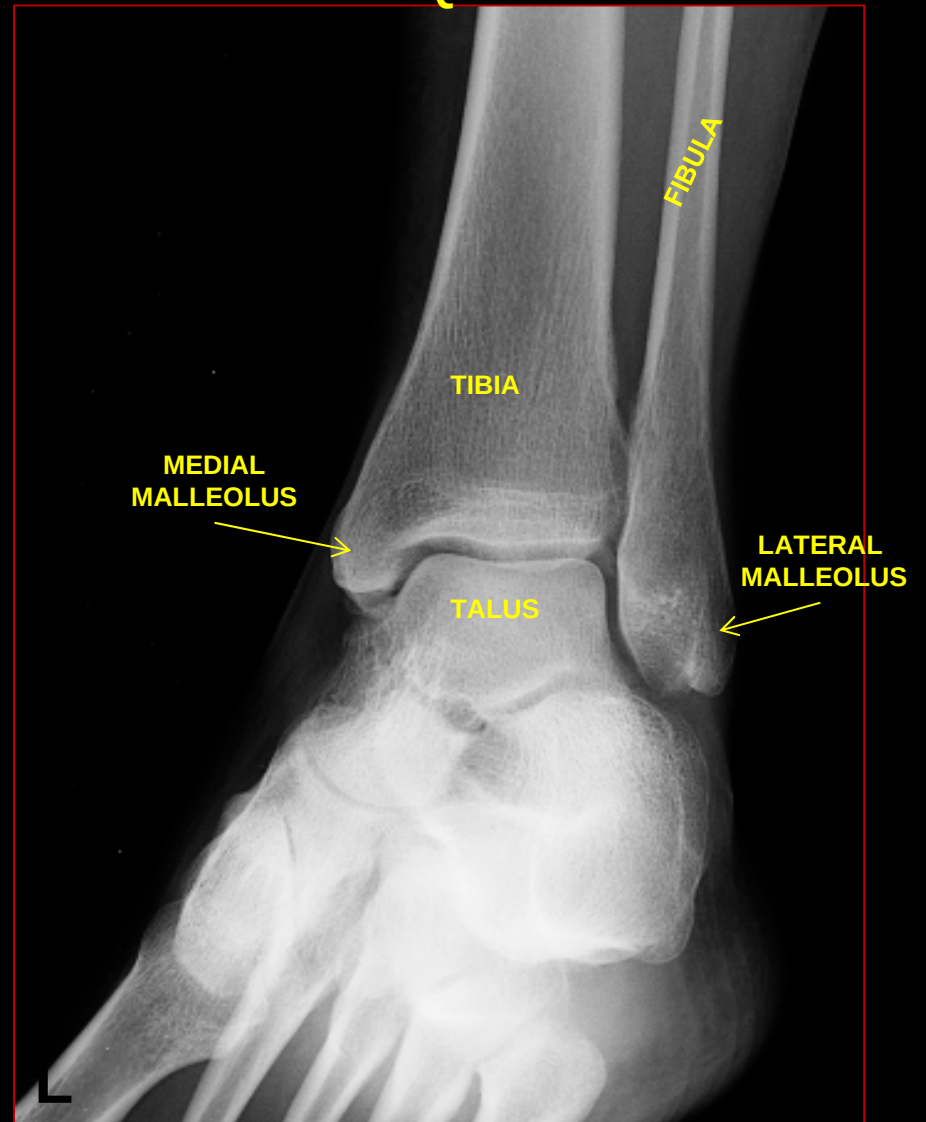

ANKLE

LATERAL VIEW



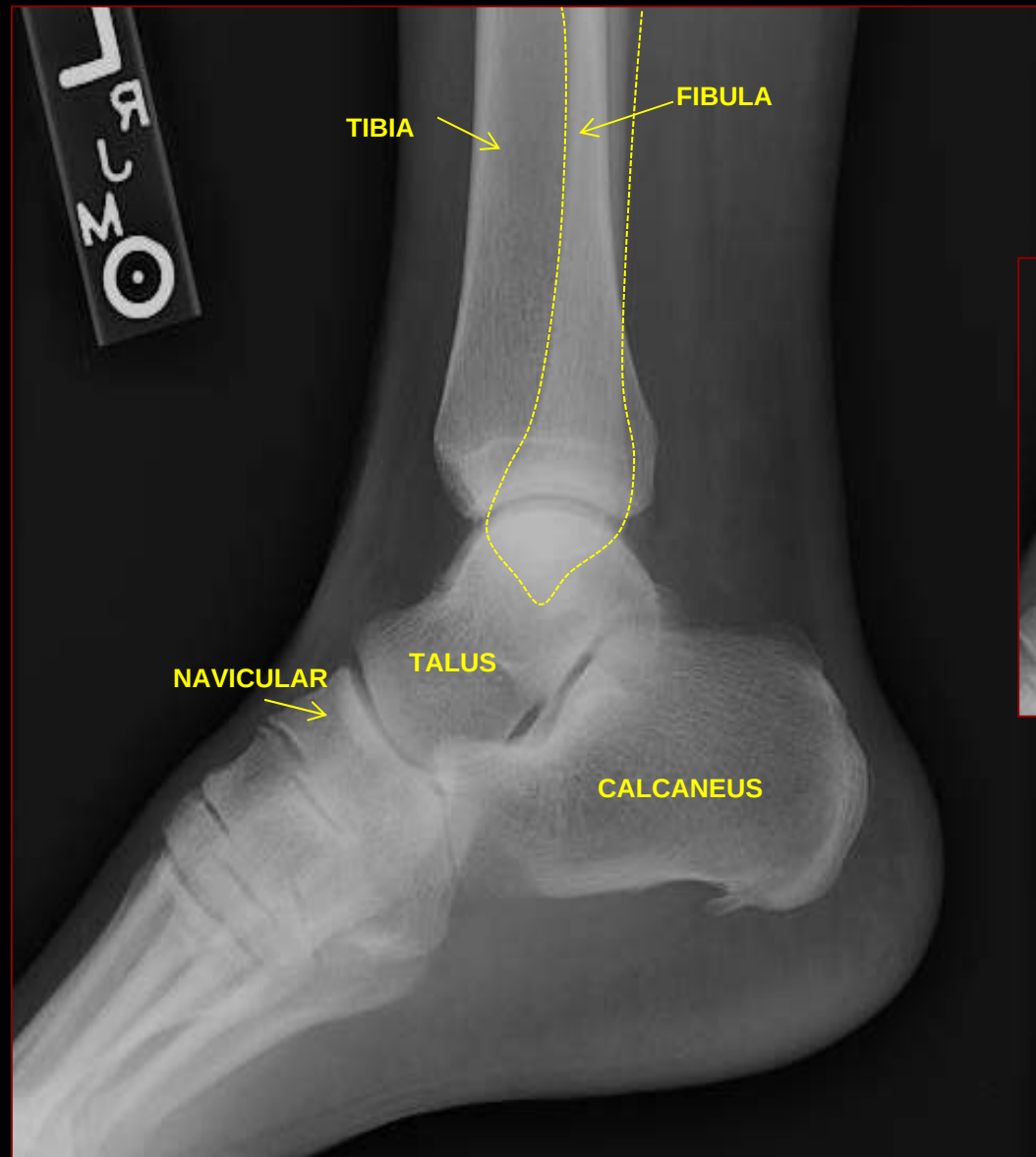

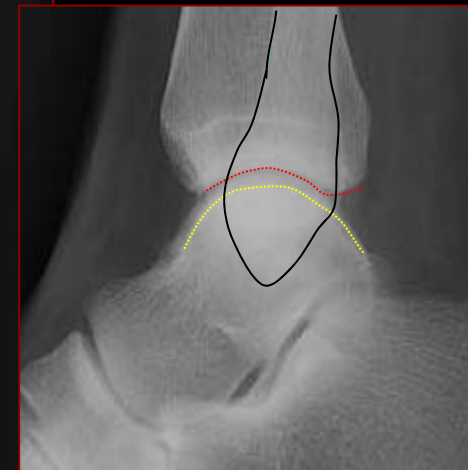

AP FOOT



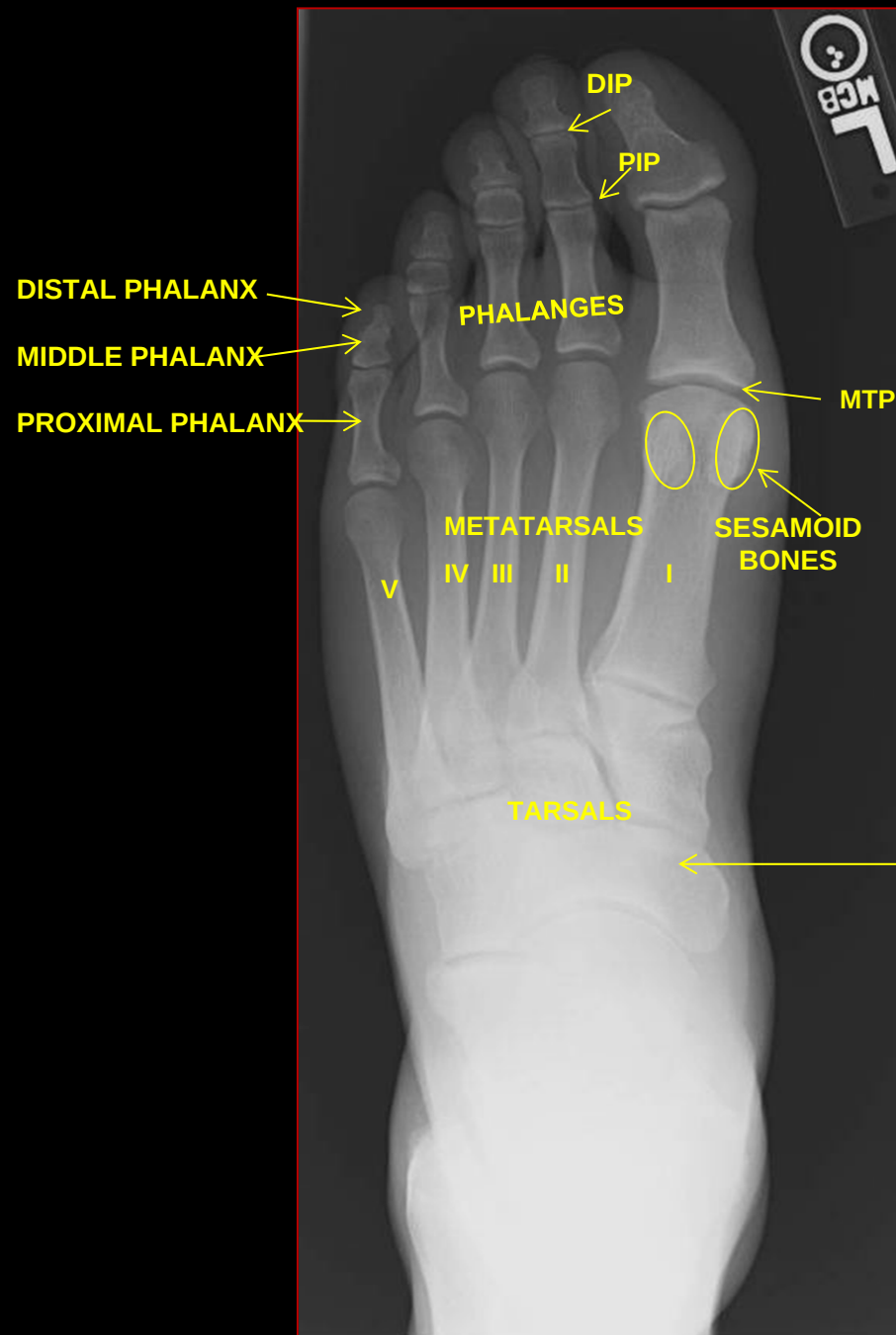

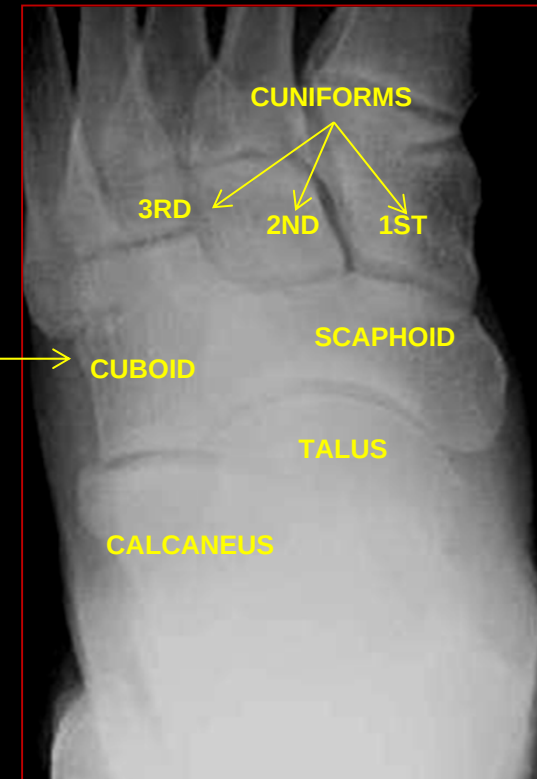

LATERAL FOOT



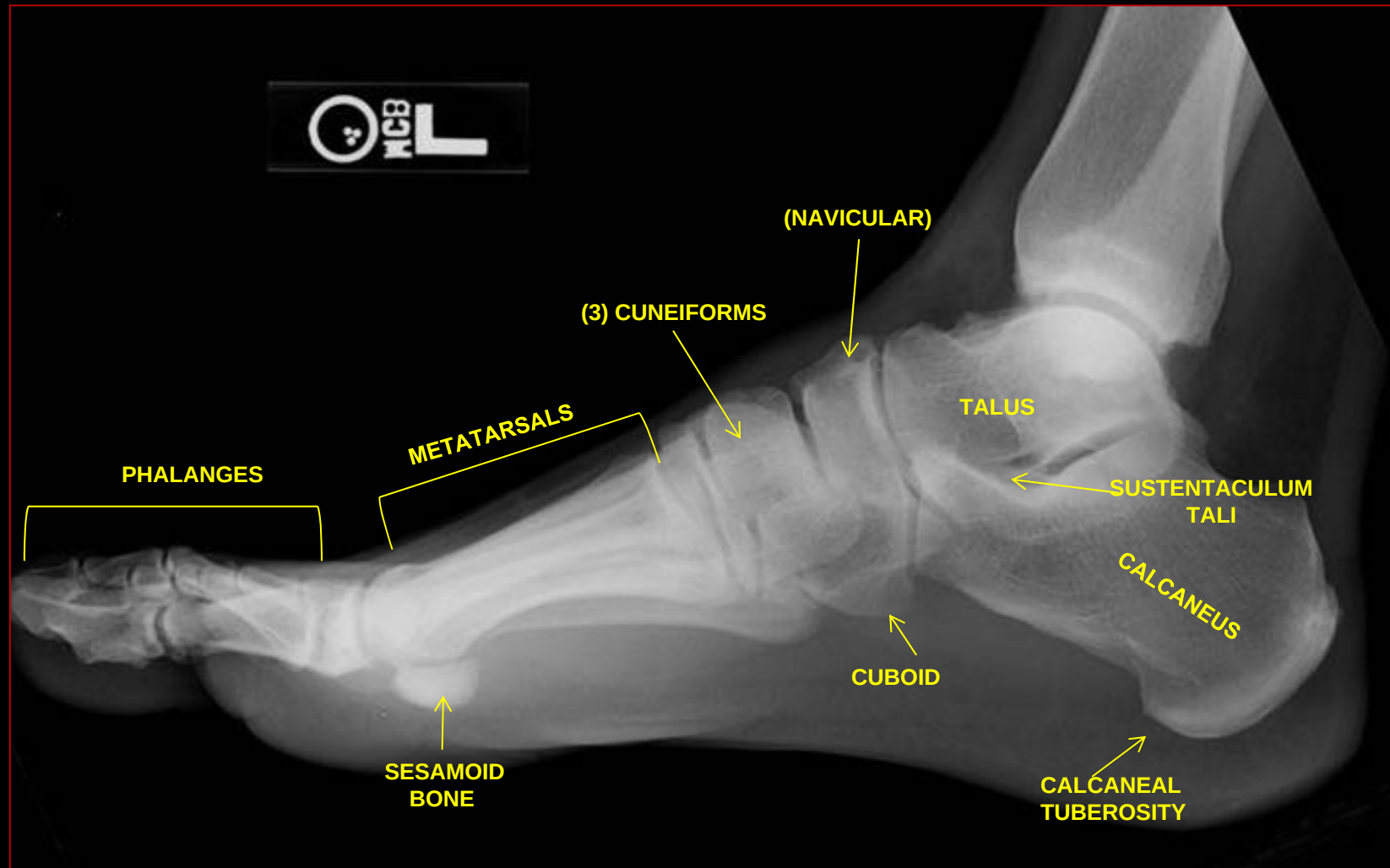

www.fisiokinesiterapia.biz

LOWER EXTREMITY ARTERIOGRAM

1. COMMON FEMORAL ARTERY
2. DEEP FEMORAL ARTERY
3. SUPERFICIAL FEMORAL ARTERY



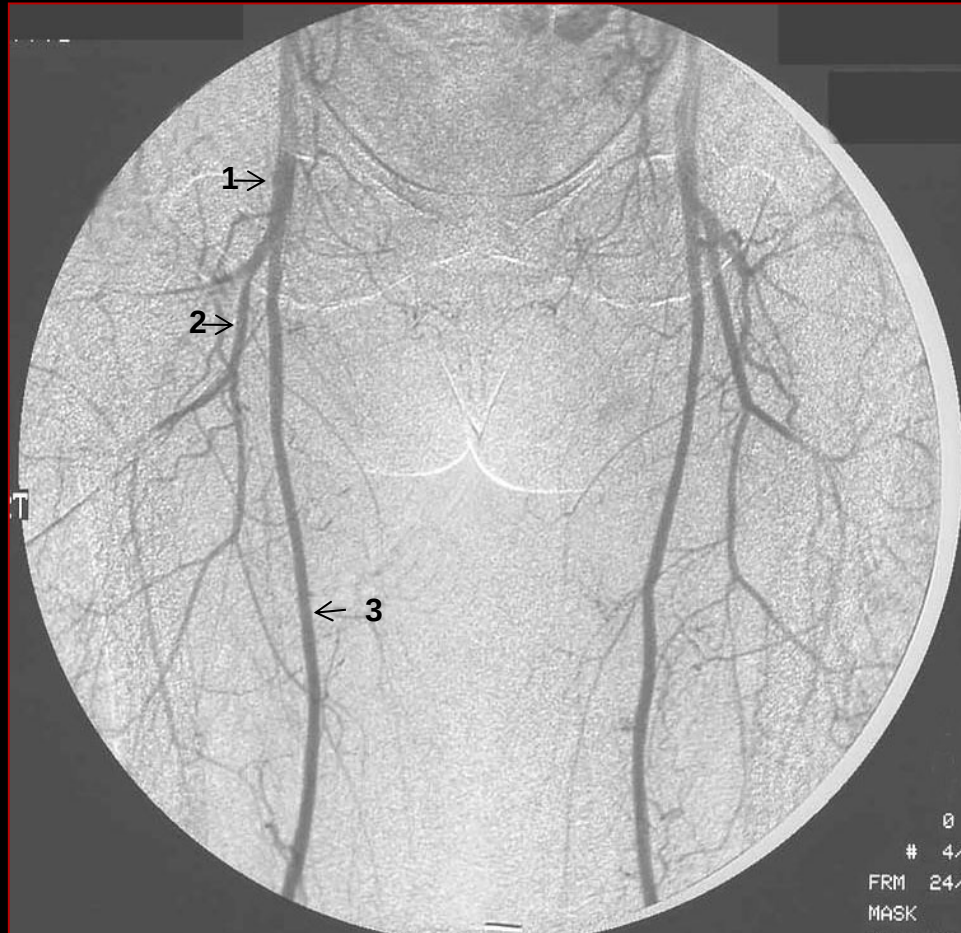

SUBTRACTION FILM



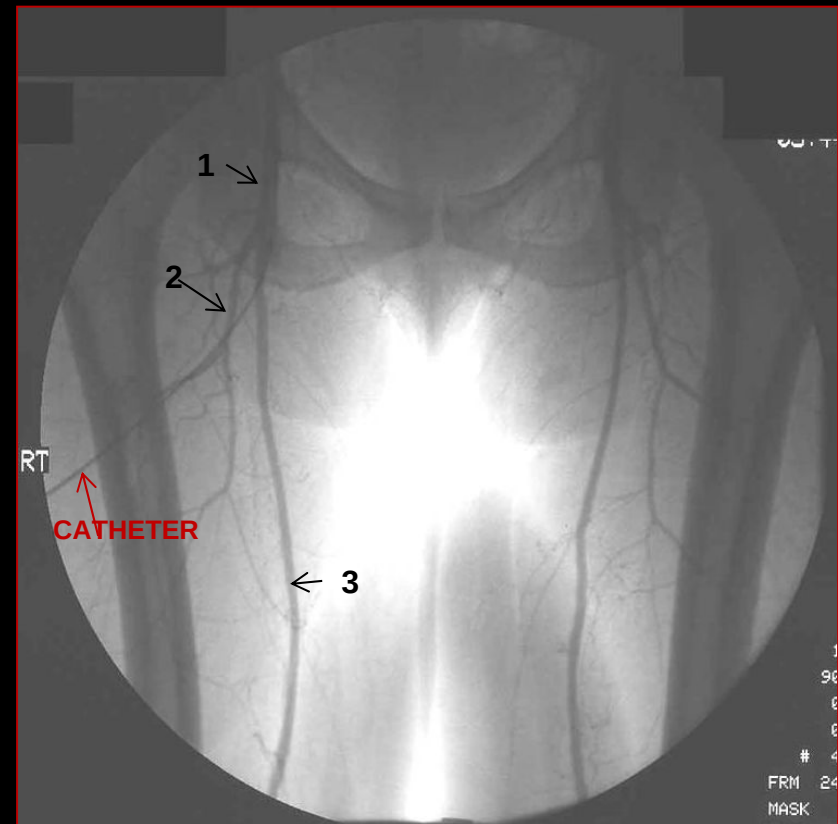

XRAY WITH CONTRAST

LOWER EXTREMITY ARTERIOGRAM

4. POPLITEAL ARTERY

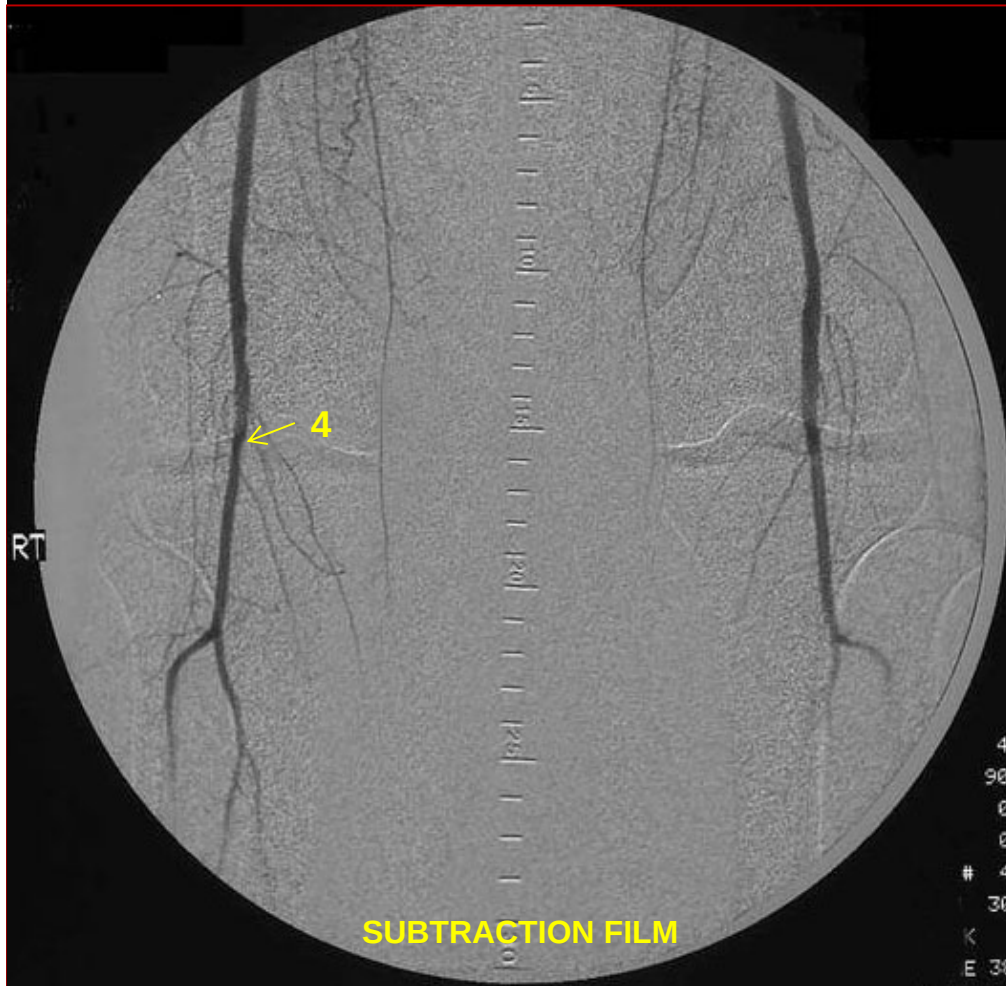

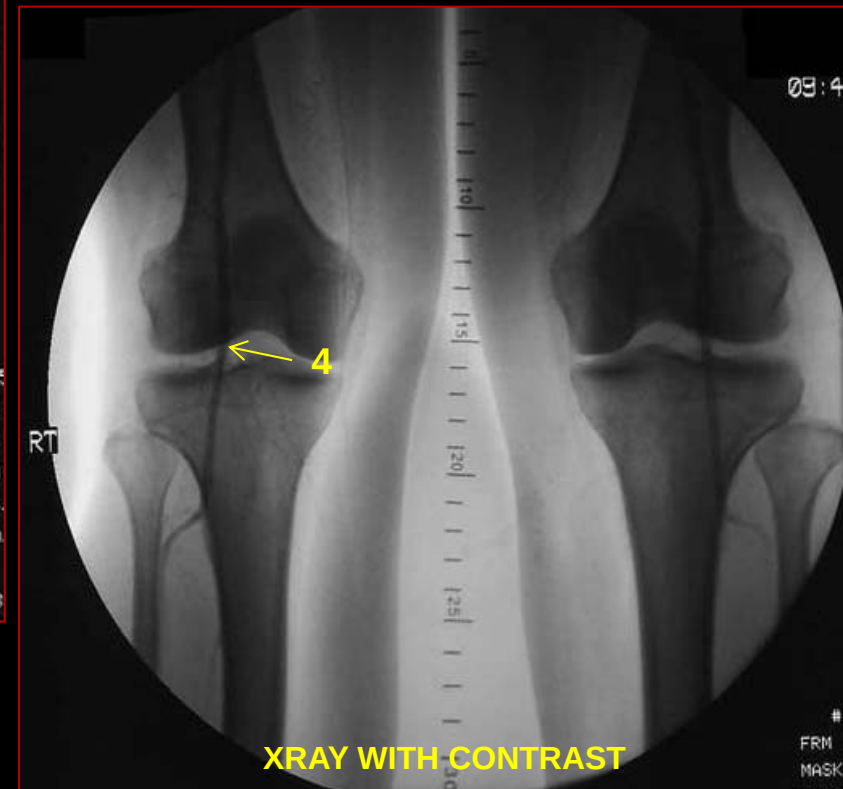

LOWER EXTREMITY ARTERIOGRAM

- 5. ANTERIOR TIBIAL ARTERY
- 6. PERONEAL ARTERY
- 7. POSTERIOR TIBIAL ARTERY

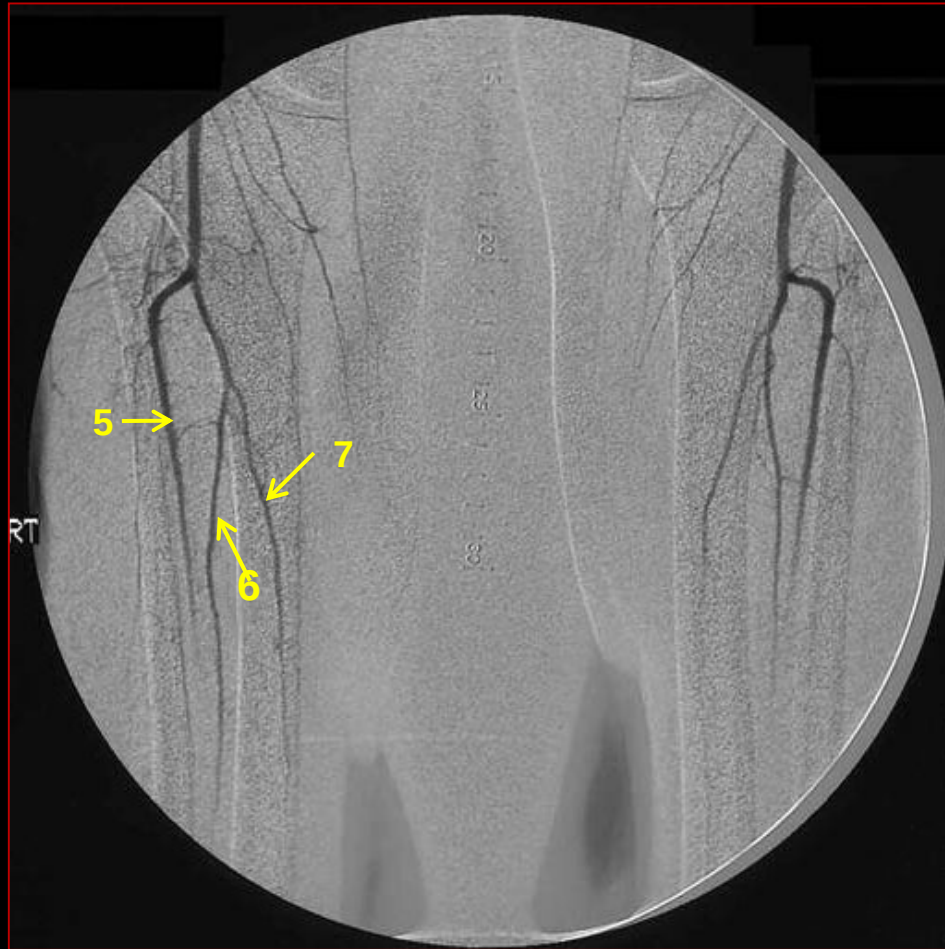

SUBTRACTION FILM



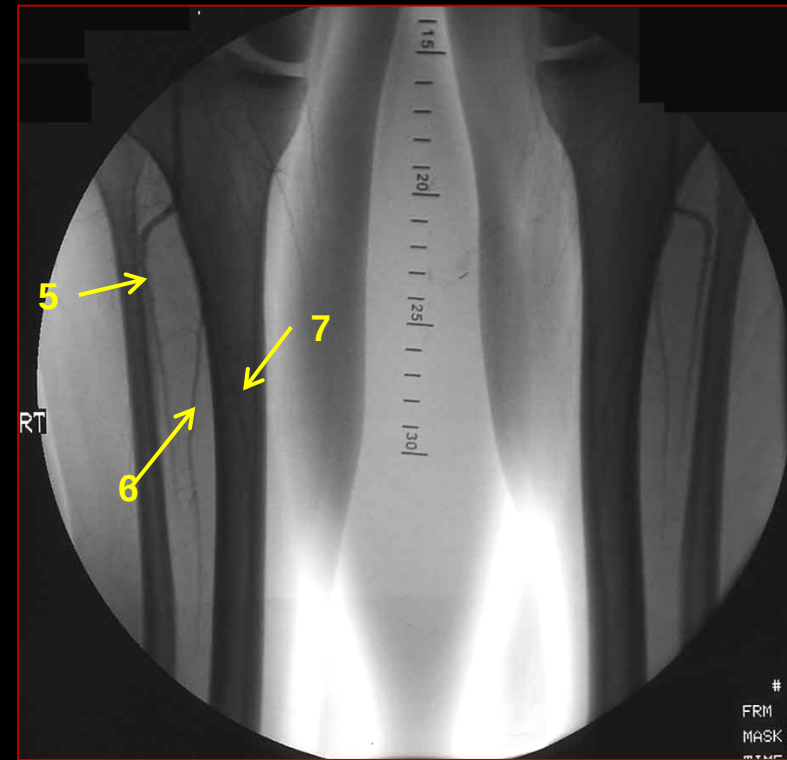

X-RAY WITH CONTRAST

LEFT LEG VENOGRAM



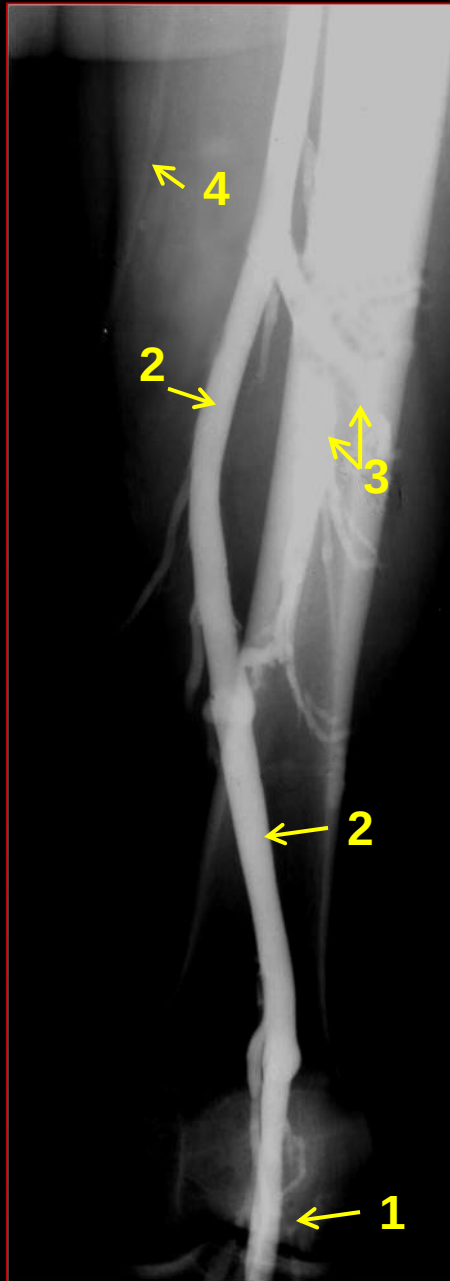

1. POPLITEAL VEIN
2. FEMORAL VEIN
3. DEEP FEMORAL VEIN
4. GREAT SAPHENOUS VEIN