# Shoulder Anatomy

[www.fisiokinesiterapia.biz](http://www.fisiokinesiterapia.biz)

# Shoulder Anatomy

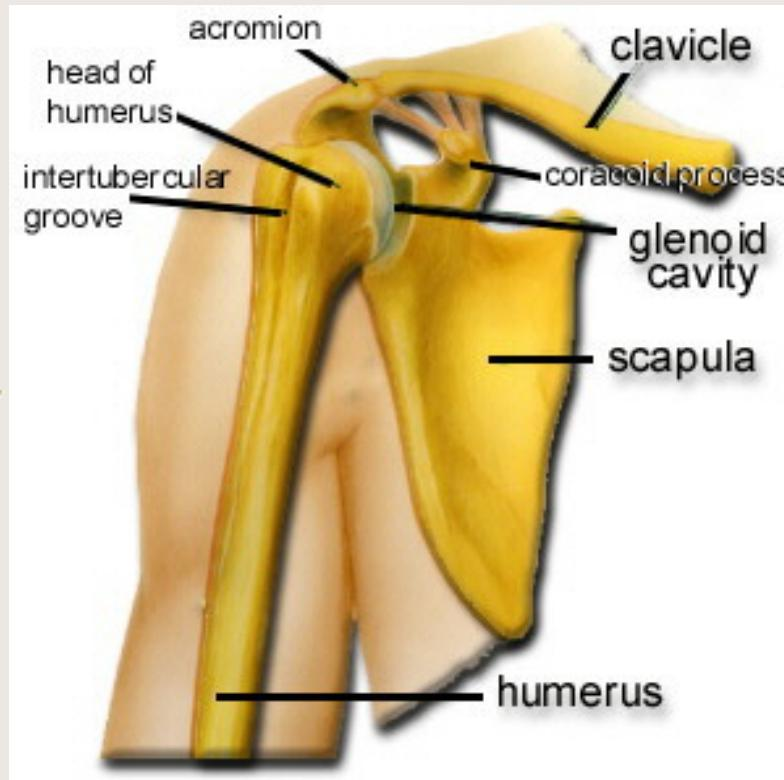

- Bones
  - Clavicle
  - Scapula
  - Humerus
- Shoulder vs Shoulder Girdle

# Shoulder Anatomy

---

- Joints
  - Sternoclavicular



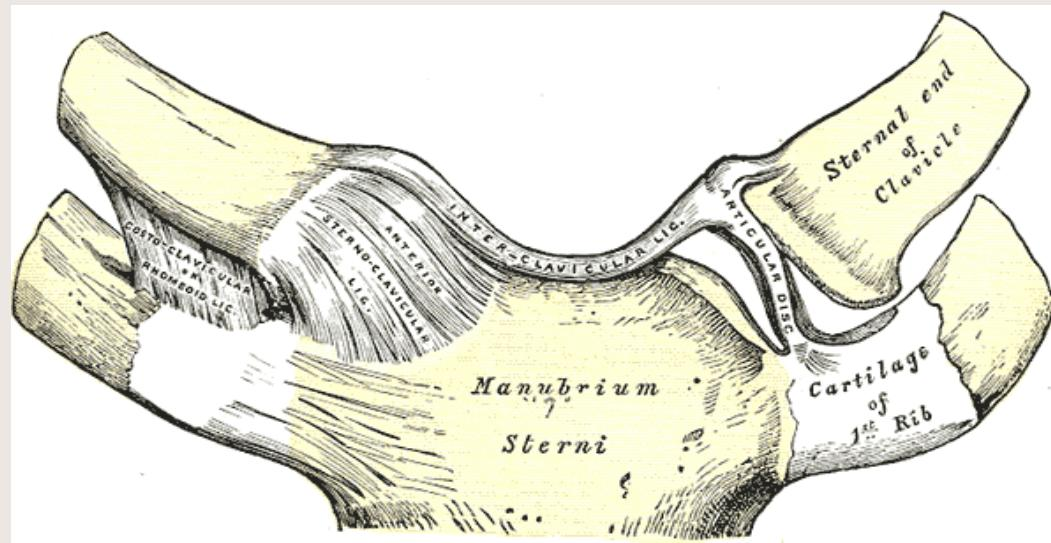

# Shoulder Anatomy



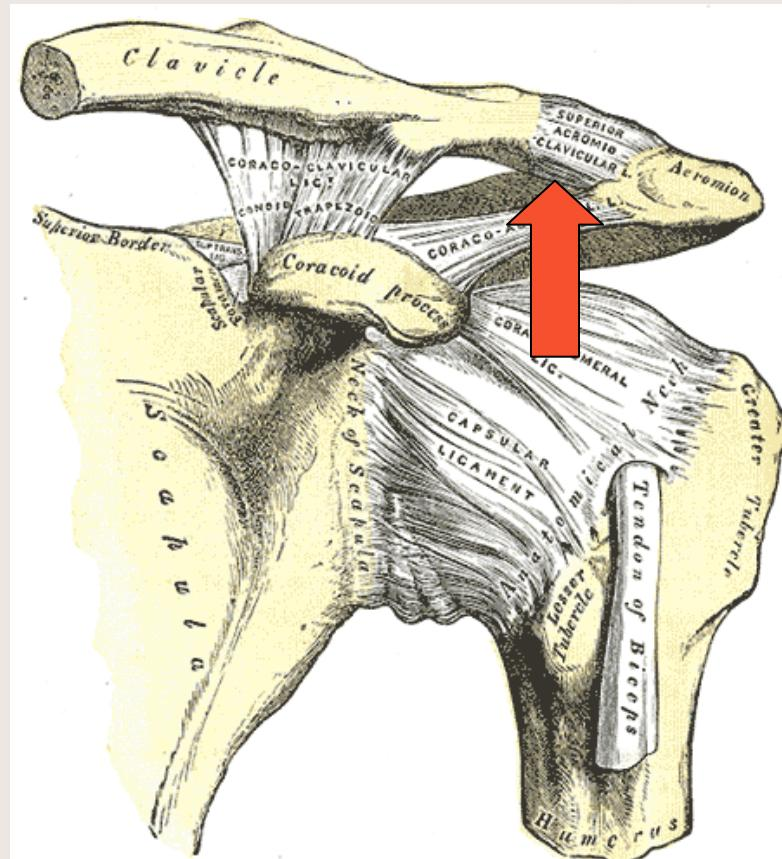

- Joints
  - Sternoclavicular
  - Acromioclavicular

# Shoulder Anatomy

- Joints
  - Sternoclavicular
  - Acromioclavicular
  - **Glenohumeral**



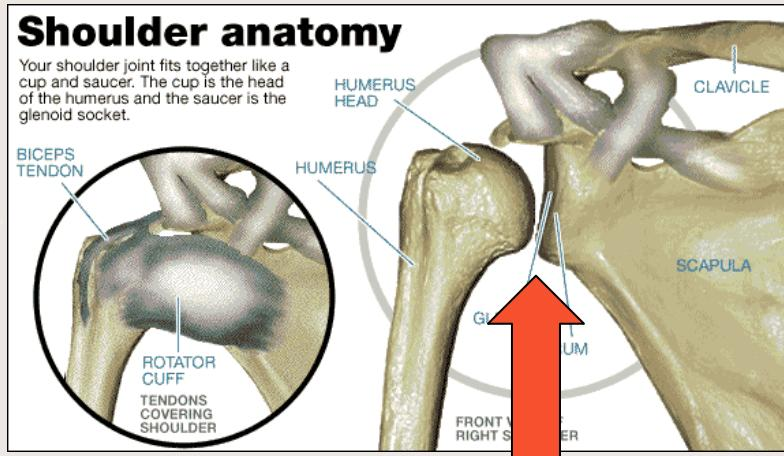

# Shoulder Anatomy

- Ligaments
  - Acromioclavicular Joint
    - Acromioclavicular Ligament



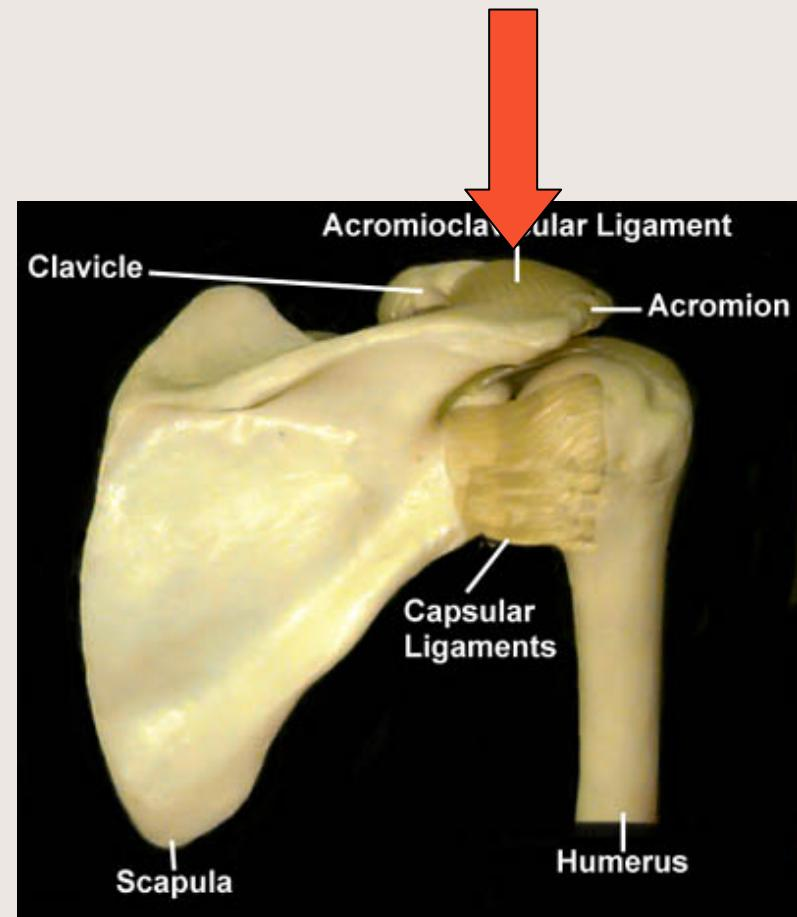

# Shoulder Anatomy

- Ligaments
  - Glenohumeral Joint
    - Glenohumeral ligaments
      - Superior
      - Middle
      - Inferior



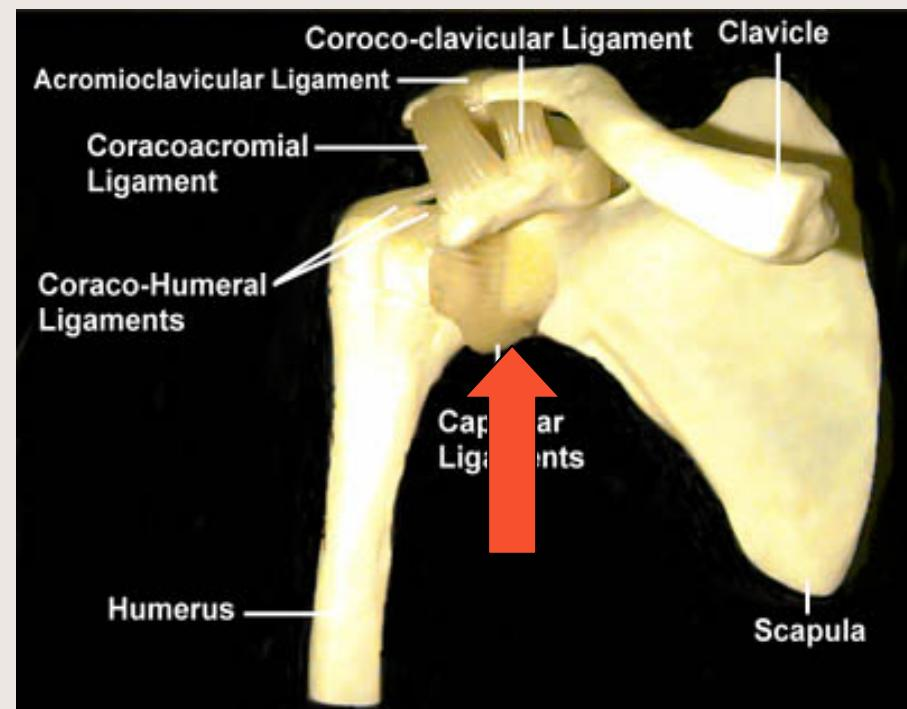

# Shoulder Anatomy

- Cartilage
  - Glenoid labrum



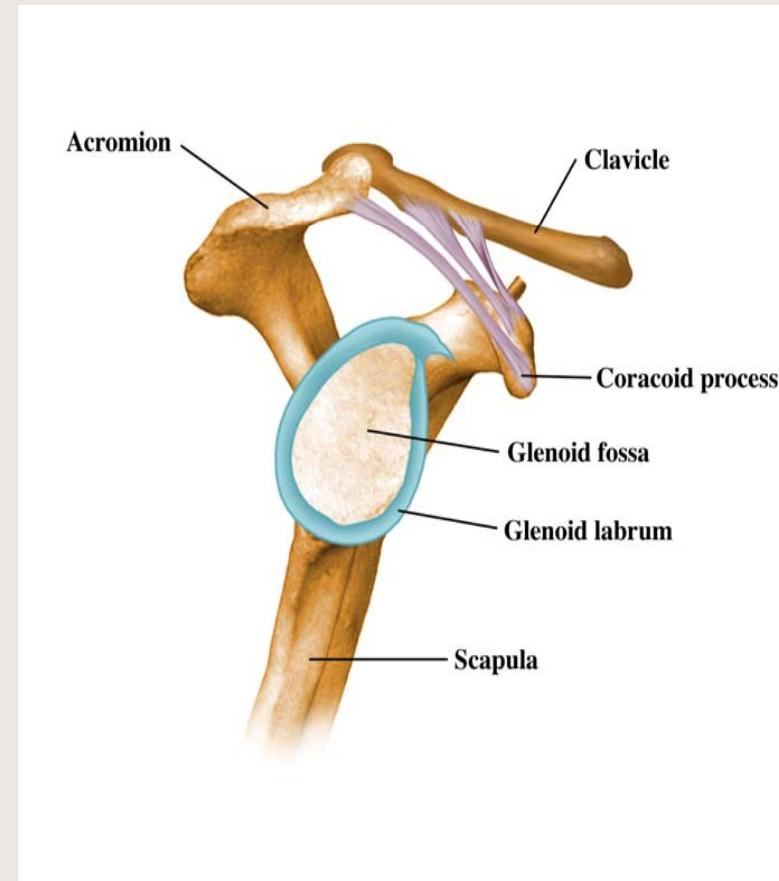

# Shoulder Anatomy

---

- Shoulder Girdle Muscles
  - Trapezius



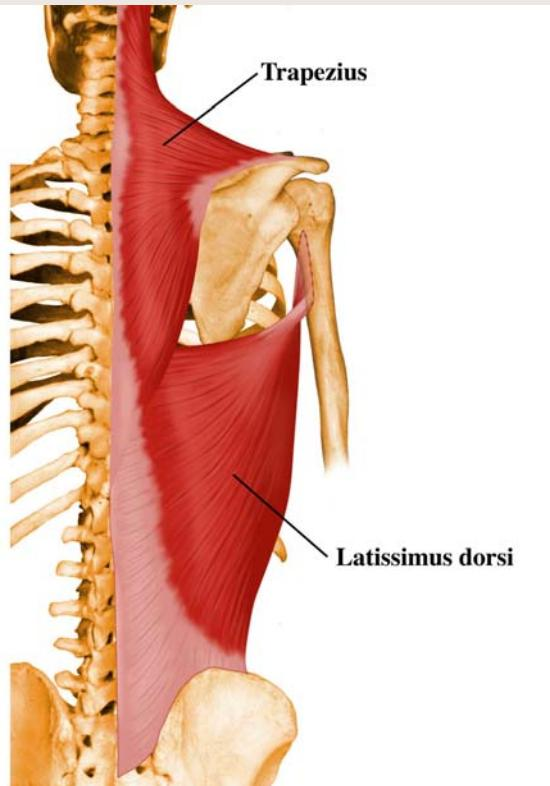

# Shoulder Anatomy

---



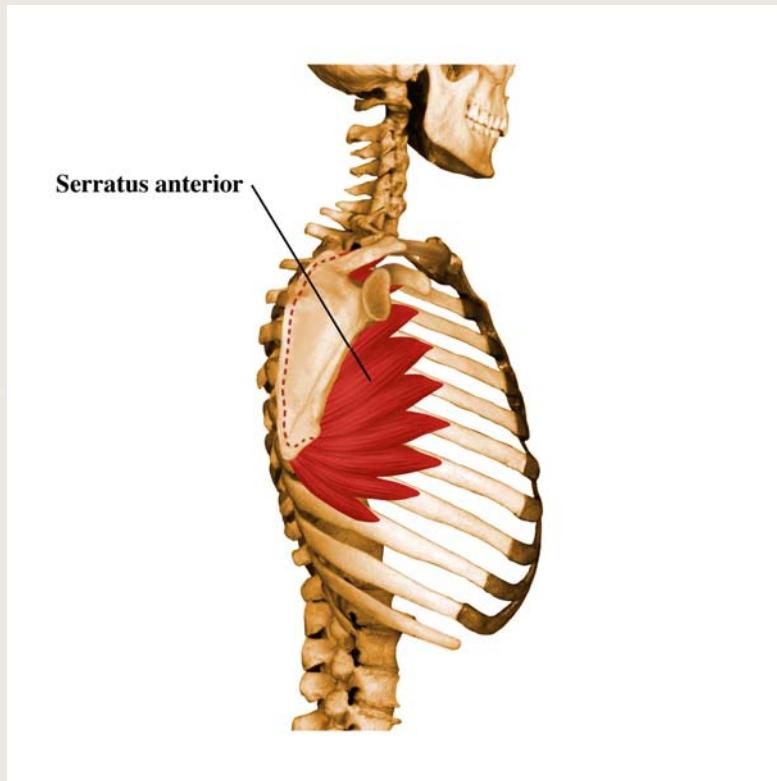

- Shoulder Girdle Muscles
  - Trapezius
  - Serratus Anterior

# Shoulder Anatomy



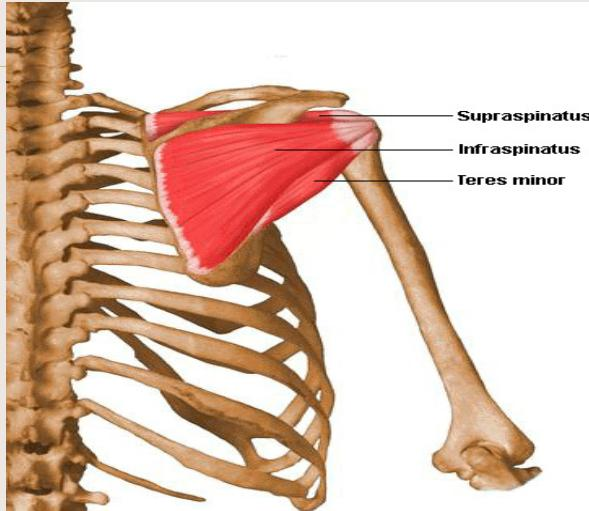

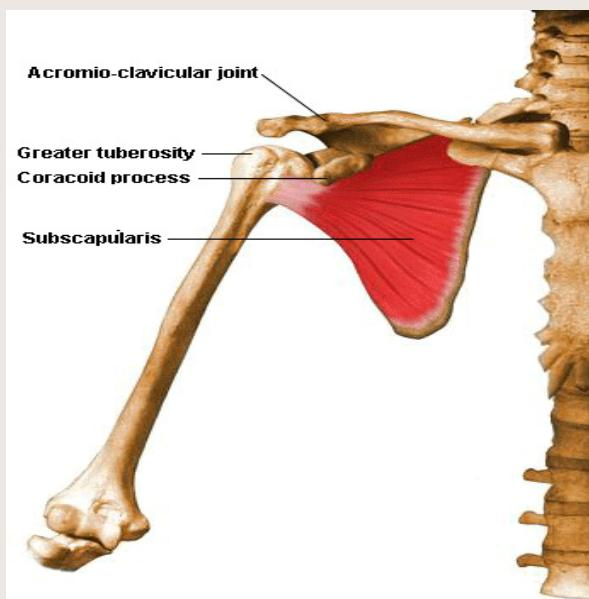

- Glenohumeral Muscles
  - Rotator Cuff
    - Supraspinatus
    - Infraspinatus
    - Teres Minor
    - Subscapularis

# Shoulder Anatomy

- Glenohumeral Muscles
  - Latissimus Dorsi



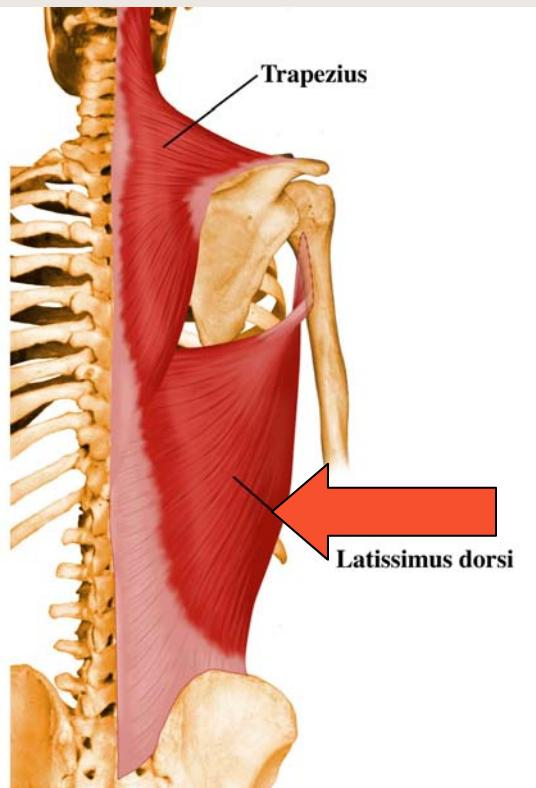

# Shoulder Anatomy

---

- Glenohumeral Muscles
  - Latissimus Dorsi
  - **Pectoralis Major**



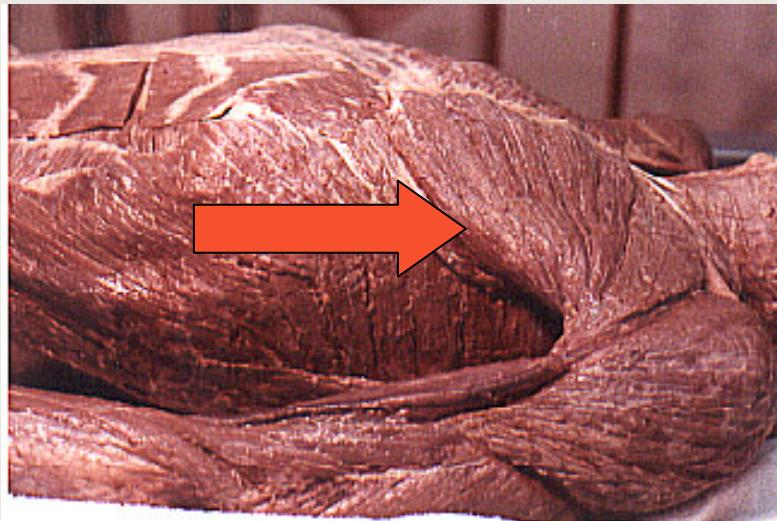

# Shoulder Anatomy



- Glenohumeral Muscles
  - Latissimus Dorsi
  - Pectoralis Major
  - **Deltoid**



# Shoulder Anatomy



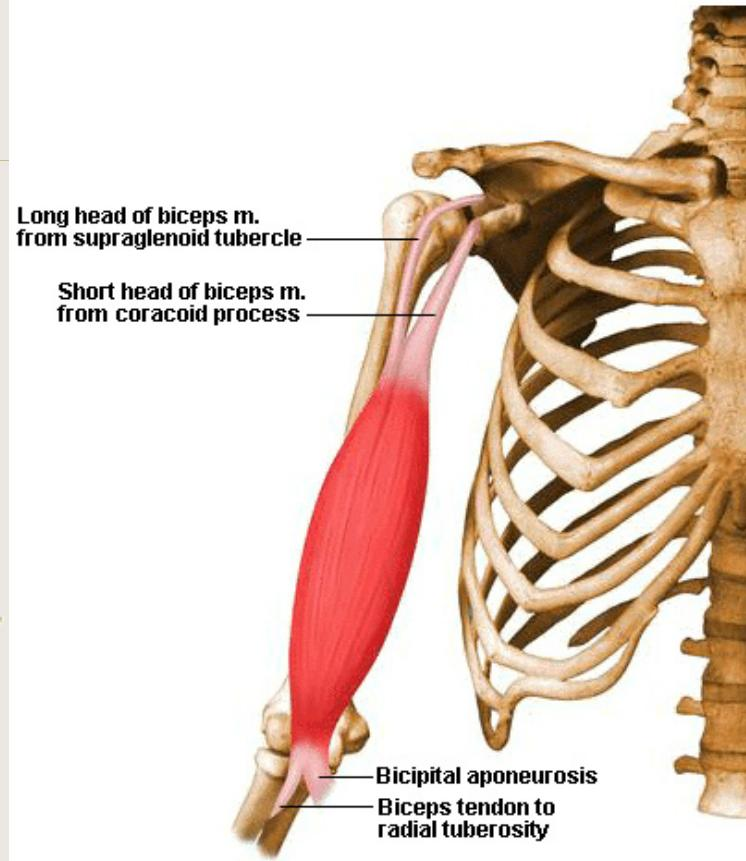

- Glenohumeral Muscles
  - Latissimus Dorsi
  - Pectoralis Major
  - Deltoid
  - Biceps



# Shoulder Anatomy

- Glenohumeral Muscles

- Latissimus Dorsi
- Pectoralis Major
- Deltoid
- Biceps
- Triceps



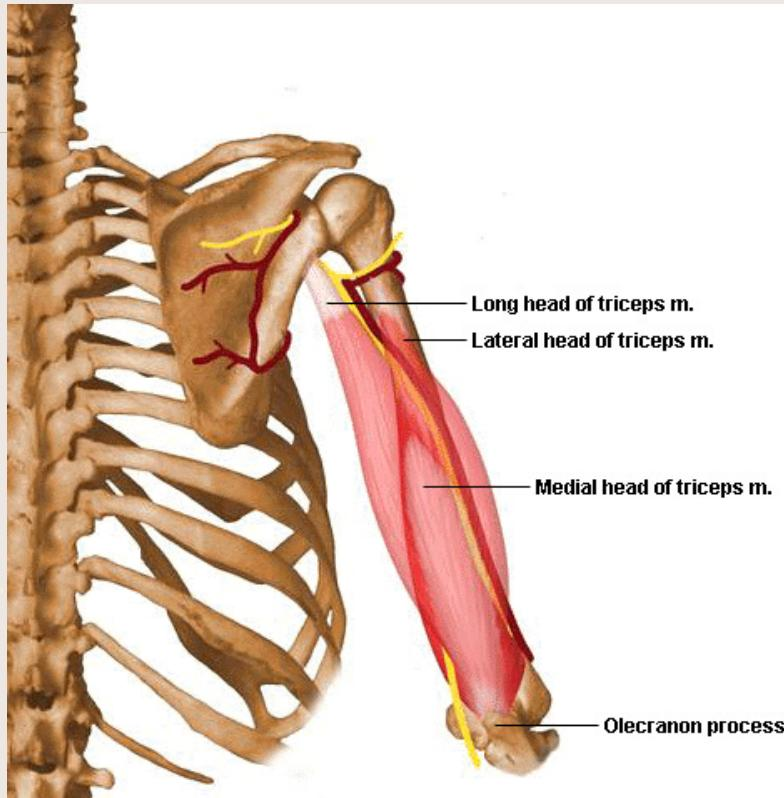

# Shoulder Anatomy

---

- Muscles as a whole



# Shoulder Anatomy



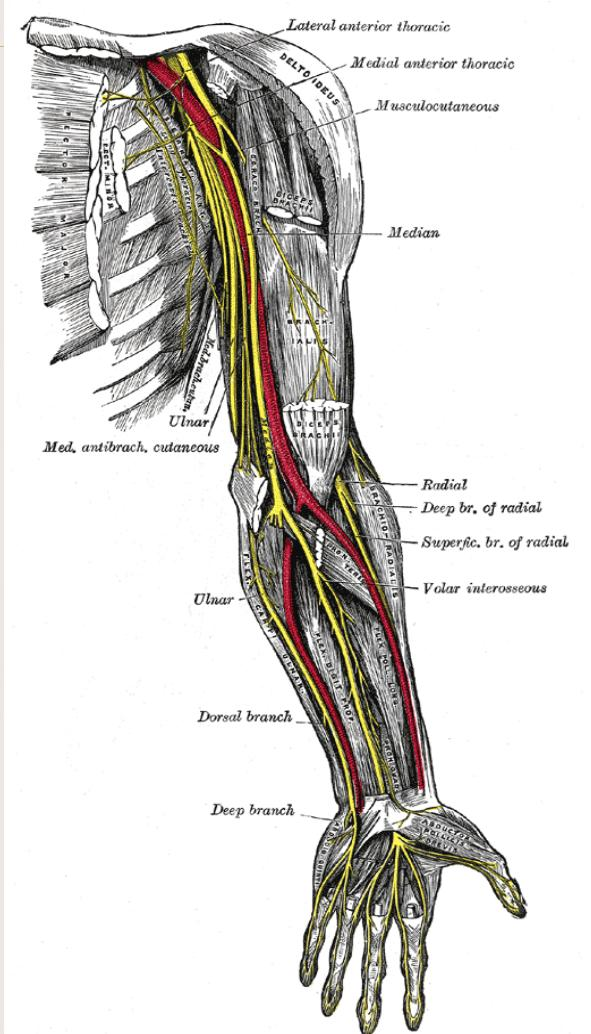

- Other structures
  - Brachial Plexus
  - Brachial Artery

